

<b>Patient Name</b> Ms. ARIFA FAYAZ 567 KRALPORA	<b>Client Name</b> Apollo Laboratories CC, Jammu & Kashmir	<b>Specimen Received</b>	18/06/2019
<b>Age/Sex</b> 35 Years/Female	<b>Client Code</b> PROF G M SHEIKH MS	<b>Specimen Type</b>	Tissue
<b>Patient ID</b> 011906180130		<b>Collection Date</b>	18/06/2019
<b>Specimen ID</b> MOLQ/B-1146/19		<b>Report Date</b>	08/07/2019

## SURGICAL PATHOLOGY REPORT

### Buttock Lipoma

#### DIAGNOSIS

### Benign Mesenchymal Lesion

Kindly co-relate clinically.

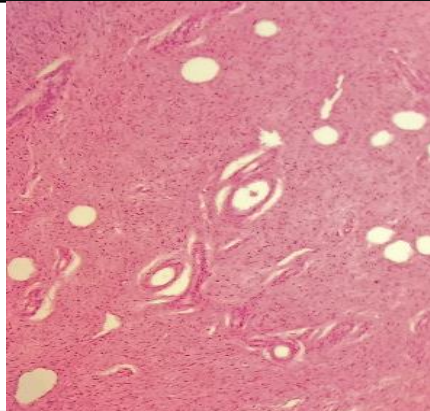

#### SPECIMEN

Buttock Lipoma

#### GROSS

Received two yellowish tissue piece 7.5x7.8cm, 5x4cm.

#### Microscopy

Section examined shows fibro collagenous, blood vessels, lipid laden macrophages, mature adipose cells.

No granuloma and no malignant cells seen.

**Note :** All biopsy specimen will be stored for 15 (fifteen)days, block and slides for 5(five) years only from the time of receipt at the laboratory. No request ,for any of the above ,will be entertained after the due date.

#### Reference

- i) Rosai and Ackerman's Surgical Pathology.
- ii) Modern Surgical Pathology.

**Gulshan Yadav, MD**  
Consultant Pathologist