

Patient Name	SHAZIA D/O M-MUQBOL	Client Name	A-One Collection Centre, Jammu & Kashmir	Specimen Received	29/06/19
Age/Sex	21 YRS/F			Specimen Type	Tissue
Patient ID	041906290013			Collection Date	29/06/19
Specimen ID	MOLQ/B-1228/19			Report Date	06/07/19

SURGICAL PATHOLOGY REPORT

Labial tag

DIAGNOSIS

Skin tag

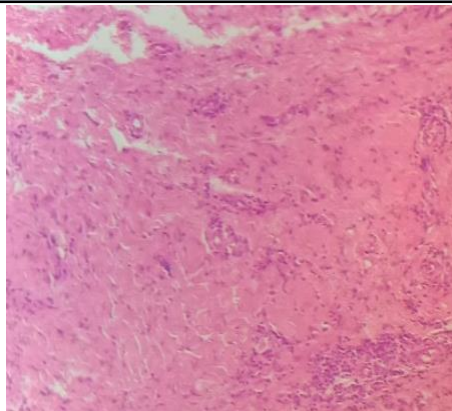

SPECIMEN

Labial tag

GROSS

Received 2.7x1.7cm grayish white tissue piece.

Microscopy

Section examined shows squamous lining epithelium with small round nucleus. Deeper tissue shows glands and inflammatory cell with fibro collagenous tissue. No granuloma and no malignant cells seen.

Note : All biopsy specimen will be stored for 15 (fifteen)days, block and slides for 5(five) years only from the time of receipt at the laboratory. No request ,for any of the above ,will be entertained after the due date.

Reference

- i) Rosai and Ackerman's Surgical Pathology.
- ii) Modern Surgical Pathology.

Gulshan Yadav, MD
Consultant Pathologist