

<b>Patient Name</b>	<b>Master. AZAD</b>	<b>Client Name</b>	Lifeaid Wellness Centre	<b>Specimen Received</b>	02/07/19
<b>RATHI</b>				<b>Specimen Type</b>	Tissue
<b>Age/Sex</b>	16 Years/Male			<b>Collection Date</b>	02/07/19
<b>Patient ID</b>	011907020483			<b>Report Date</b>	05/07/19
<b>Specimen ID</b>	MOLQ/B-1255/19				

## SURGICAL PATHOLOGY REPORT Appendix

### DIAGNOSIS

### ACUTE APPENDICITIS

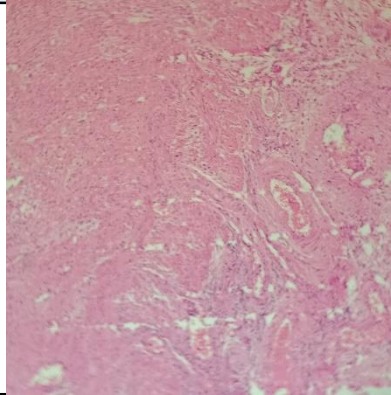

#### **SPECIMEN**

Appendix

#### **GROSS**

Received 5.3x1.2cm long appendix. Cut section shows fecolith.

#### **Microscopy**

Section examined shows lymphoid follicles with ulcerative mucosa. Deeper tissue shows inflammatory cells (polymorphs and lymphocytes). No granuloma seen. No malignant cells seen.

**Note :** All biopsy specimen will be stored for 15 (fifteen)days, block and slides for 5(five) years only from the time of receipt at the laboratory. No request ,for any of the above ,will be entertained after the due date.

#### **Reference**

- i) Rosai and Ackerman's Surgical Pathology.
- ii) Modern Surgical Pathology.

**Gulshan Yadav, MD**  
Consultant Pathologist