

<b>Patient Name</b>	<b>Mr. AKHLAKH</b>	<b>Client Name</b>	Global Diagnostic Center,	<b>Specimen Received</b>	30/06/19
<b>Age/Sex</b>	17 Years/Male	<b>Tauru</b>		<b>Specimen Type</b>	Tissue
<b>Patient ID</b>	011906300256			<b>Collection Date</b>	30/06/19
<b>Specimen ID</b>	MOLQ/B-1242/19			<b>Report Date</b>	05/07/19

## SURGICAL PATHOLOGY REPORT

### Tonsillectomy

#### DIAGNOSIS

**Bilateral Tonicilitous.**

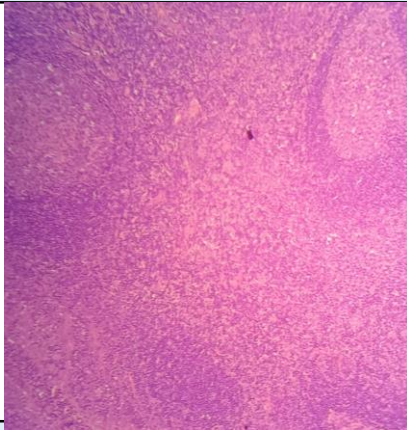

#### **SPECIMEN**

Tonsillectomy

#### **GROSS**

Received two grayish white tissue piece measuring 2x1.3cm , 1.8x1.7 cm in single container.

#### **Microscopy**

Section examined shows lymphoid follicle with (lymphocytes, centrocytes, centroblasts). Surrounded by fibro collagenous tissue lining epithelium. No granuloma and no malignant cells.

**Note :** All biopsy specimen will be stored for 15 (fifteen)days, block and slides for 5(five) years only from the time of receipt at the laboratory. No request ,for any of the above ,will be entertained after the due date.

#### **Reference**

- i) Rosai and Ackerman's Surgical Pathology.
- ii) Modern Surgical Pathology.

**Gulshan Yadav, MD**  
Consultant Pathologist