Patient Name	Mrs. BHARPAI 33838	Client Name	Pushpanjali Hospital	Specimen Received	29/06/19
Age/Sex	41 Years/Female	(Rewari)		Specimen Type	Tissue
Patient ID Specimen ID	011906290281 MOLQ/B-1234/19			Collection Date Report Date	29/06/19 05/07/19

SURGICAL PATHOLOGY REPORT

Uterus with Cervix

DIAGNOSIS

Leiomyoma

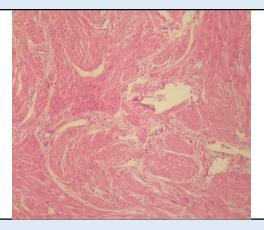

SPECIMEN Uterus with Cervix

GROSS

Received 12x8 cm uterus with cervix with with 10x6.5cm fibroid and obliterating endometrial cavity already cut open.

Microscopy

Section examined shows 1)Cervix with mononuclear inflammatory cells

2) Fibroid with interlacing muscle bundles

Note : All biopsy specimen will be stored for 15 (fifteen)days, block and slides for 5(five) years only from the time of receipt at the laboratory. No request ,for any of the above ,will be entertained after the due date.

Reference

i) Rosai and Ackerman's Surgical Pathology.ii) Modern Surgical Pathology.

Report generated at MolQ Laboratory, Gurgaon

Jsh

Gulshan Yadav, MD Consultant Pathologist