

Patient Name	Ms Kusum	Client Name	Walk-In	Specimen Received	27-Jun-2019
Age/Sex	32 Years/Female			Specimen Type	Tissue
Patient ID	011906270354	Ref. Doctor	Dr. Amit Verma	Collection Date	27-Jun-2019
Specimen ID	MOLQ/B-1210-19			Report Date	04-Jul-2019

SURGICAL PATHOLOGY REPORT

Vaginal Wart

DIAGNOSIS

Consistent with clinical findings
(VAGINAL WART)

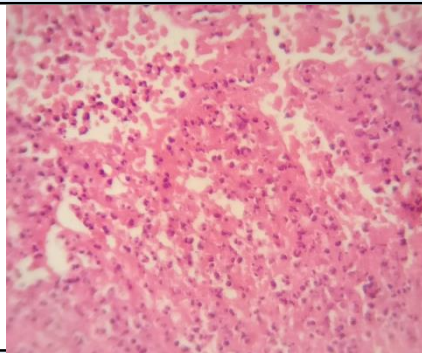

SPECIMEN

Vaginal Wart

GROSS

Received tiny grayish white tissue piece.

Microscopy

1. Section examined shows few keratin flakes with fibrocollagenous tissue with small blood vessels, large number of inflammatory cells (polymorphs, lymphocytes).
2. No granuloma and no malignant cells seen.

Note : All biopsy specimen will be stored for 15 (fifteen)days, block and slides for 5(five) years only from the time of receipt at the laboratory. No request ,for any of the above ,will be entertained after the due date.

Reference

- i) Rosai and Ackerman's Surgical Pathology.
- ii) Modern Surgical Pathology.

Gulshan Yadav, MD
Consultant Pathologist