

Patient Name	Mrs. UMA DEVI	Client	Accurate Path (C), Agra	Specimen Received	29/06/2019
Age/Sex	30 Years/Female			Specimen Type	Tissue
Patient ID	011906290014	Ordering Physician	DR JYOTI GUPTA JI	Collection Date	29/06/2019
Specimen ID	MOLQ/B-1222/19			Report Date	03/07/2019

SURGICAL PATHOLOGY REPORT

Vesicular mole

DIAGNOSIS

Hydatidiform mole.

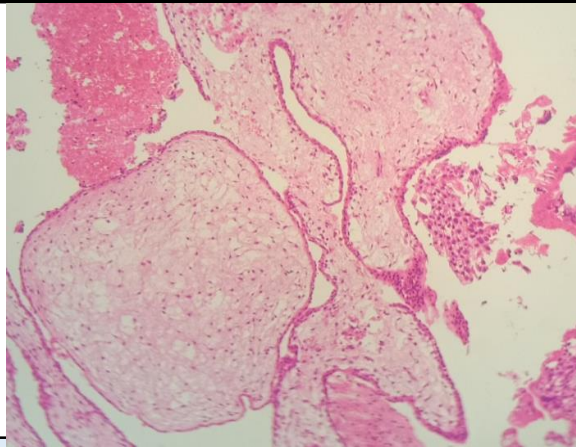

SPECIMEN

Vesicular mole

GROSS

Received multiple grayish white tissue piece.

Microscopy

Section examined shows trophoblastic cells and hydropic changes in few trophoblastic cells with blood clot and decidual cells.

Note : All biopsy specimen will be stored for 15 (fifteen)days, block and slides for 5(five) years only from the time of receipt at the laboratory. No request ,for any of the above ,will be entertained after the due date.

Reference

- i) Rosai and Ackerman's Surgical Pathology.
- ii) Modern Surgical Pathology.

Gulshan Yadav, MD
Consultant Pathologist