

Patient Name	Mr. HARENDRA	Client Name	Accurate Path (C), Agra	Specimen Received	29/06/2019
Age/Sex	19 Years/Male	Ref. Doctor	DR SANJEEV UPADHAYA	Specimen Type	Tissue
Patient ID	011906290013			Collection Date	29/06/2019
Specimen ID	MOLQ/B-1224/19			Report Date	03/07/2019

SURGICAL PATHOLOGY REPORT

APPENDIX.

DIAGNOSIS

ACUTE APPENDICITIS

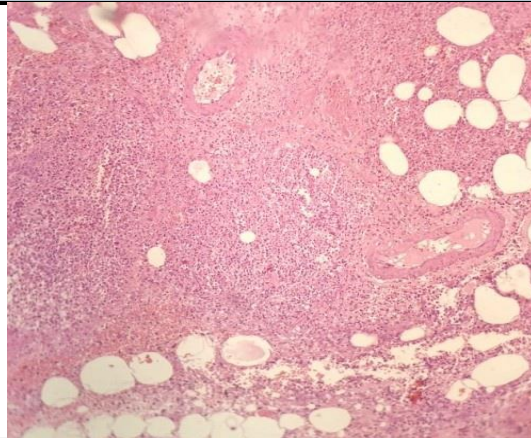

SPECIMEN

Appendix.

GROSS

Received 7.1X1.9cm long appendix. Cut section shows feco-lith.

Microscopy

1. Section examined shows lymphoid follicles with ulcerative mucosa. Deeper tissue shows inflammatory cells (polymorphs, lymphocytes and few histiocytes).

Note : All biopsy specimen will be stored for 15 (fifteen)days, block and slides for 5(five) years only from the time of receipt at the laboratory. No request ,for any of the above ,will be entertained after the due date.

Reference

- i) Rosai and Ackerman's Surgical Pathology.
- ii) Modern Surgical Pathology.

Gulshan Yadav, MD
Consultant Pathologist