

Patient Name	Mr. BEER SINGH	Client Name	Pushpanjali Hospital	Specimen Received	26/06/2019
Age/Sex	60 Years/Male	(Rewari)		Specimen Type	Tissue
Patient ID	011906260339	.		Collection Date	26/06/2019
Specimen ID	MOLQ/B-1201/19			Report Date	03/07/2019

SURGICAL PATHOLOGY REPORT

Index finger swelling

DIAGNOSIS

Infective Lesion.

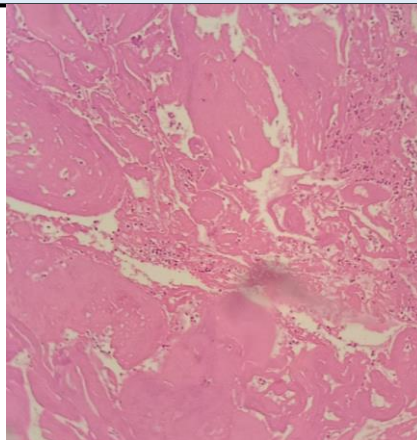

SPECIMEN

Index finger swelling

GROSS

Received multiple grayish white tissue piece.

Microscopy

1. Section examined shows fibro collagenous tissue necrosis with bony tissue and large number of inflammatory cells(polymorphs, pus cells and lymphocyte.

No well formed granuloma and no malignant cells seen.

Note : All biopsy specimen will be stored for 15 (fifteen)days, block and slides for 5(five) years only from the time of receipt at the laboratory. No request ,for any of the above ,will be entertained after the due date.

Reference

- i) Rosai and Ackerman's Surgical Pathology.
- ii) Modern Surgical Pathology.

Gulshan Yadav, MD
Consultant Pathologist