

Patient Name	Mr. SUNIL KUMAR	Client Name	Vedic Hospital, Gurgaon	Specimen Received	23-Jun-2019
Age/Sex	38 Years/Male			Specimen Type	Tissue
Patient ID	011906230107			Collection Date	23-Jun-2019
Specimen ID	MOLQ/B-1185-19			Report Date	02-Jul-2019

SURGICAL PATHOLOGY REPORT

Colonoscopy

DIAGNOSIS

Chronic Inflammation.

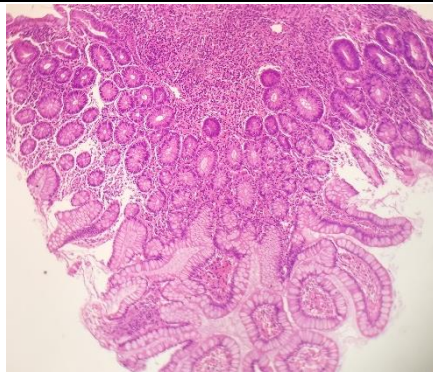

SPECIMEN

Colonoscopy

GROSS

Received multiple tiny grayish white tissue.

Microscopy

1. Section examined shows mucosal lining epithelium with columnar cells. Submucosa shows glands with mononuclear inflammatory cells (lymphocytes plasma cells and histiocytes).
2. No granuloma and no malignant cells seen.

Note : All biopsy specimen will be stored for 15 (fifteen)days, block and slides for 5(five) years only from the time of receipt at the laboratory. No request ,for any of the above ,will be entertained after the due date.

Reference

- i) Rosai and Ackerman's Surgical Pathology.
- ii) Modern Surgical Pathology.

Gulshan Yadav, MD
Consultant Pathologist