

Patient Name Mrs. SEEMA
Age/Sex 47 Years/Female
Patient ID 011906190145
Specimen ID MOLQ/B-1158-19

Client Name Vedic Hospital,
Gurgoan

Specimen Received 19-Jun-2019
Specimen Type Tissue
Collection Date 19-Jun-2019
Report Date 27-Jun-2019

SURGICAL PATHOLOGY REPORT

Uterus with Cervix

DIAGNOSIS

CHRONIC CERVICITIS

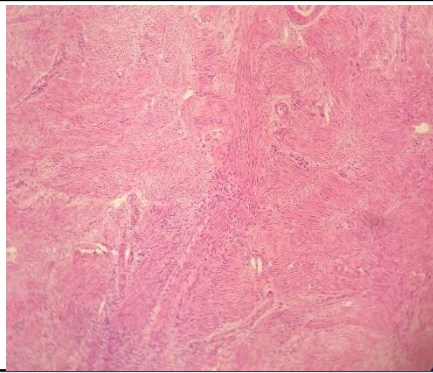

SPECIMEN

Uterus with Cervix

GROSS

Received 10x5.6cm uterus with cervix with bilateral adnexa. Ovary size 3x2 cm, 2x2 cm.

Microscopy


Section examined shows

- 1) Endometrium with proliferative phase
- 2) Myometrium with muscle bundles
- 3) Cervix with mononuclear inflammatory cells
- 4) Ovary with simple cyst and tube unremarkable
- 5) Other ovary and tube unremarkable

Note : All biopsy specimen will be stored for 15 (fifteen) days, block and slides for 5 (five) years only from the time of receipt at the laboratory. No request, for any of the above, will be entertained after the due date.

Reference

- i) Rosai and Ackerman's Surgical Pathology.
- ii) Modern Surgical Pathology.



Gulshan Yadav, MD
Consultant Pathologist