

Patient Name	Mr. INDERJEET	Client Name	Pushpanjali Hospital (Rewari)	Specimen Received	13/06/2019
Age/Sex	30 Years/Male	Client Code	MolQ1789CM	Specimen Type	Tissue
Patient ID	011906130279	Ref Physician	DR.KULDEEP	Collection Date	13/06/2019
Specimen ID	MOLQ/B-1111/19			Report Date	24/06/2019

SURGICAL PATHOLOGY REPORT

Finger swelling

DIAGNOSIS

Pyogenic Granuloma

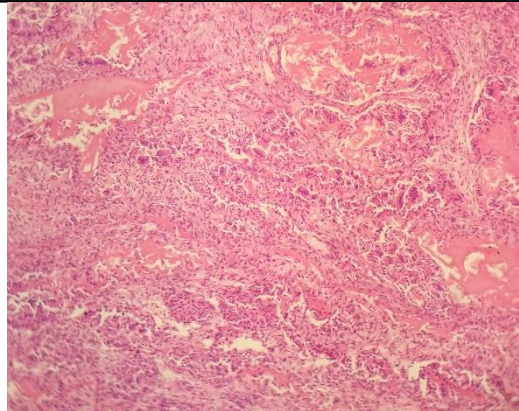

SPECIMEN

Finger swelling

GROSS

Received 1x1cm greyish white tissue piece.

Microscopy

Section examined blood vessels , fibro collagenous tissue, inflammatory cells and mature adipose cells seen.

Note : All biopsy specimen will be stored for 15 (fifteen)days, block and slides for 5(five) years only from the time of receipt at the laboratory. No request ,for any of the above ,will be entertained after the due date.

Reference

- i) Rosai and Ackerman's Surgical Pathology.
- ii) Modern Surgical Pathology.

Gulshan Yadav, MD
Consultant Pathologist