

Patient Name	Ms. SUBHASHITA	Client Name	Vedic Hospital	Specimen Received	17-Jun-2019
Age/Sex	28 Years/Female		Gurgaon	Specimen Type	Tissue
Patient ID	011906170162	Client Code	MolQ1492CM	Collection Date	17-Jun-2019
Specimen ID	MOLQ/B-1144-19	Ref. Doctor		Report Date	24-Jun-2019

SURGICAL PATHOLOGY REPORT

Missed abortion

DIAGNOSIS

Molar Pregnancy

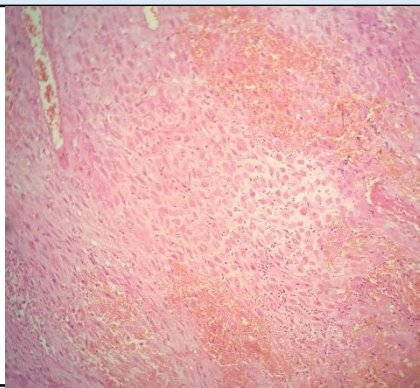

SPECIMEN

Missed abortion

GROSS

Received multiple greyish white tissue piece.

Microscopy

1. Section examined decidual cells with trophoblastic cells, blood clot. Few trophoblastic cells shows hydropic changes.

Note : All biopsy specimen will be stored for 15 (fifteen)days, block and slides for 5(five) years only from the time of receipt at the laboratory. No request ,for any of the above ,will be entertained after the due date.

Reference

- i) Rosai and Ackerman's Surgical Pathology.
- ii) Modern Surgical Pathology.



Gulshan Yadav, MD
Consultant Pathologist