

Patient Name PADGAMPORA	Mrs.SAKEENA/ 35 Years/Female	Client Name Jammu & Kashmir	A-One Collection Centre, Specimen Received	15/06/2019
Age/Sex		Ordering Physician DR JAVEED (MS)	Specimen Type	Tissue
Patient ID	041906150030		Collection Date	15/06/2019
Specimen ID	MOLQ/B-1127/19		Report Date	21/06/2019

SURGICAL PATHOLOGY REPORT

Gall bladder

DIAGNOSIS

CHOLECYSTITIS

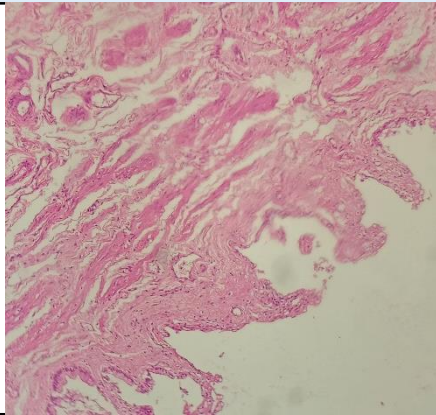

SPECIMEN

Gall bladder

GROSS

Received 6x2.9cm long gall bladder already cut open without stones.

Microscopy

Section examined shows Autolytic changes with ulcerative mucosa and rokitansky aschoff sinus (irregularly shaped tubular structures lined by cuboidal lining epithelium with round to oval nucleus) with fibro collagenous tissue and inflammatory cells (lymphocytes).

Note : All biopsy specimen will be stored for 15 (fifteen)days, block and slides for 5(five) years only from the time of receipt at the laboratory. No request ,for any of the above ,will be entertained after the due date.

Reference

- i) Rosai and Ackerman's Surgical Pathology.
- ii) Modern Surgical Pathology.

Gulshan Yadav, MD
Consultant Pathologist