

Patient Name	Mr. HAMIDULLAH AHANGER /KATHSOO	Client Name	Patients Care Clinical Laboratory, Jammu & Kashmir	Specimen Received	13/06/19
Age/Sex	32 Years/Male	Specimen Type		Collection Date	13/06/19
Patient ID	011906120054	Report Date			21/06/2019
Specimen ID	MOLQ/B-1114/19				

SURGICAL PATHOLOGY REPORT

Nasal cavity

DIAGNOSIS

Suggestive of Pyogenic Granuloma.

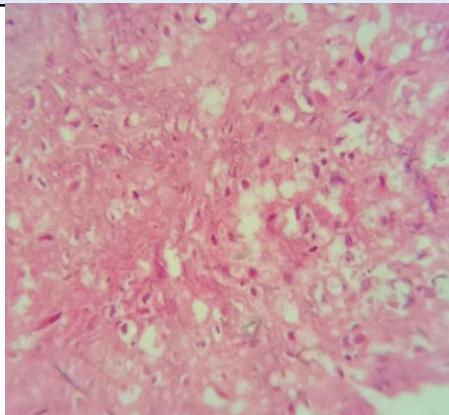

SPECIMEN

Nasal cavity

GROSS

Received very tiny tissue piece.

Microscopy

Section examined shows a bit of fibrocollagenous tissue with small blood vessels surrounded by fibrocollagenous tissue and few inflammatory cells. No granuloma and no malignant cells seen in biopsy received.

Note : All biopsy specimen will be stored for 15 (fifteen)days, block and slides for 5(five) years only from the time of receipt at the laboratory. No request ,for any of the above ,will be entertained after the due date.

Reference

- i) Rosai and Ackerman's Surgical Pathology.
- ii) Modern Surgical Pathology.

**Gulshan Yadav, MD
Consultant Pathologist**