

Patient Name Mrs. KHAZIR MOHAMMAD	Client Name Apollo Laboratories CC,	Specimen Received 31/05/19
Age/Sex 60 Years/male	Jammu & Kashmir	Specimen Type Tissue
Patient ID 011905310261	Ordering Physician DR MIR MUSHTAQ MS	Collection Date 31/05/19
Specimen ID MOLQ/B-1031/19		Report Date 15/06/19

SURGICAL PATHOLOGY REPORT

Thigh swelling

DIAGNOSIS

Hyperkeratotic lesion.

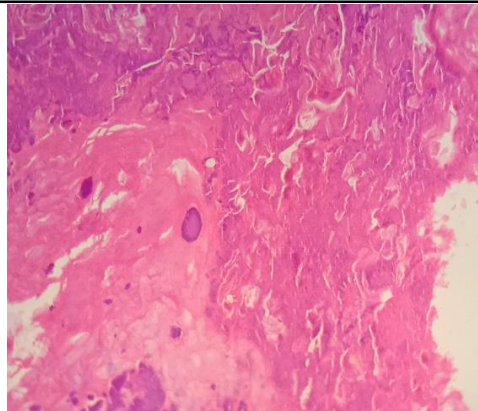

SPECIMEN

Thigh swelling

GROSS

Received 1x1cm greyish white tissue piece.

Microscopy

Section examined shows fibro collagenous tissue with hyperkeratosis with degenerated cells, inflammatory cells. No granuloma and no malignant cells seen.

Note : All biopsy specimen will be stored for 15 (fifteen)days, block and slides for 5(five) years only from the time of receipt at the laboratory. No request ,for any of the above ,will be entertained after the due date.

Reference

- i) Rosai and Ackerman's Surgical Pathology.
- ii) Modern Surgical Pathology.

Gulshan Yadav, MD
Consultant Pathologist