

Patient Name	Ms. REHANA /REBBAN	Client Name	Patients Care Clinical	Specimen Received	17/05/19
SPN			Laboratory, Jammu & Kashmir	Specimen Type	Tissue
Age/Sex	27 Years/Female			Collection Date	17/05/19
Patient ID	011905150415			Report Date	20/06/2019
Specimen ID	MOLQ/B-892/19				

SURGICAL PATHOLOGY REPORT

Missed abortion

DIAGNOSIS

Product of Conception.

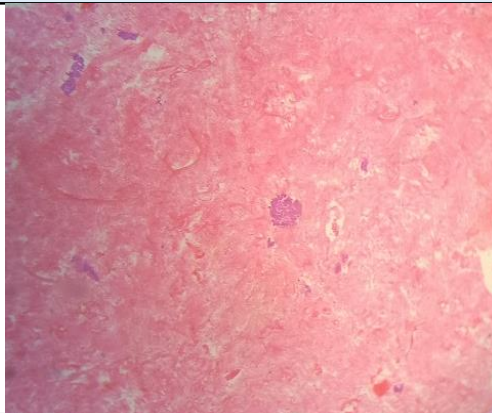

SPECIMEN

Missed abortion

GROSS

Received 7x4cm greyish white tissue piece cut section shows blood clot.

Microscopy

Section examined shows trophoblastic cells with blood clot.

Note : All biopsy specimen will be stored for 15 (fifteen)days, block and slides for 5(five) years only from the time of receipt at the laboratory. No request ,for any of the above ,will be entertained after the due date.

Reference

- i) Rosai and Ackerman's Surgical Pathology.
- ii) Modern Surgical Pathology.

**Gulshan Yadav, MD
Consultant Pathologist**