

Patient Name	Ms. DHANWATI 32829	Client Name	Pushpanjali Hospital (Rewari)	Specimen Received	14/06/2019
Age/Sex	51 Years/Female			Specimen Type	Tissue
Patient ID	011906140252			Collection Date	14/06/2019
Specimen ID	MOLQ/B-1118/19			Report Date	18/06/2019

SURGICAL PATHOLOGY REPORT

Uterus

DIAGNOSIS

Leiomyoma

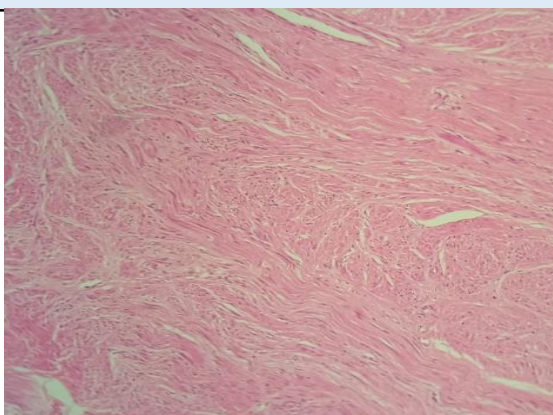

SPECIMEN

Uterus

GROSS

Received 10x5cm uterus with cervix. Cut section shows 6x6cm fibroid obliterating endometrial cavity.

Microscopy

Section examined shows
 Fibroid with interlacing muscle bundles.
 Myometrium with muscle bundles.
 Cervix with mononuclear inflammatory cells.

Note : All biopsy specimen will be stored for 15 (fifteen)days, block and slides for 5(five) years only from the time of receipt at the laboratory. No request ,for any of the above ,will be entertained after the due date.

Reference

- i) Rosai and Ackerman's Surgical Pathology.
- ii) Modern Surgical Pathology.

Gulshan Yadav, MD
Consultant Pathologist