

Patient Name	Miss. RITIKA	Client Name	Pushpanjali Hospital (Rewari)	Specimen Received	12/06/2019
Age/Sex	17 Years/Female			Specimen Type	Tissue
Patient ID	011906120363			Collection Date	12/06/2019
Specimen ID	MOLQ/B-1107/19			Report Date	17/06/2019

SURGICAL PATHOLOGY REPORT

Right ovarian dermoid cyst

DIAGNOSIS

Dermoid cyst

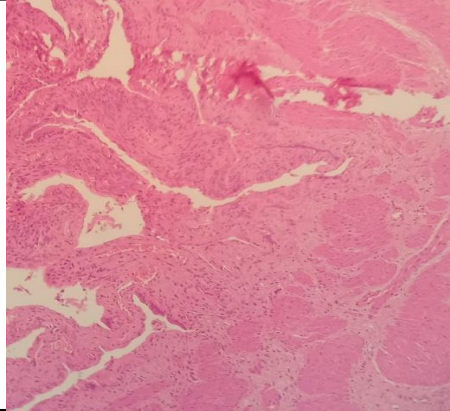

SPECIMEN

Right ovarian dermoid cyst

GROSS

Received 7x5.5cm cystic greyish white tissue piece.
Cut section shows cheese material with hair.

Microscopy

Section examined shows squamous lining epithelium keratin flakes mature adipose cells and ovarian tissue.

Note : All biopsy specimen will be stored for 15 (fifteen)days, block and slides for 5(five) years only from the time of receipt at the laboratory. No request ,for any of the above ,will be entertained after the due date.

Reference

- i) Rosai and Ackerman's Surgical Pathology.
- ii) Modern Surgical Pathology.



Gulshan Yadav, MD
Consultant Pathologist