

Patient Name GAGAL	Ms. FAREEDA 478	Client Name Jammu & Kashmir	Apollo Laboratories CC,	Specimen Received 12/06/19
Age/Sex	35 Years/Female	Ordering Physician	PROF G M SHEIKH MD	Specimen Type Tissue
Patient ID	011906110315			Collection Date 12/06/19
Specimen ID	MOLQ/B-1100/19			Report Date 15/06/19

SURGICAL PATHOLOGY REPORT

Neck swelling

DIAGNOSIS

LIPOMA

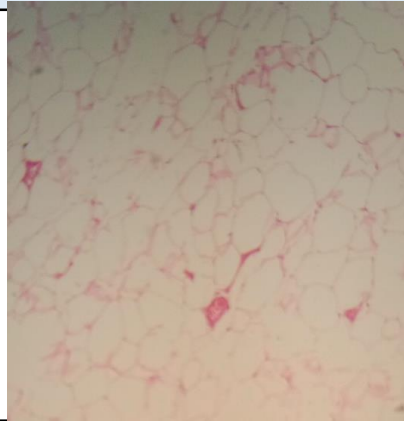

SPECIMEN

Neck swelling

GROSS

Received 3x2.2cm greyish white tissue piece with skin attached.

Microscopy

Section examined shows mature adipose cells with fibocollagenous tissue and few inflammatory cells. No malignant and no granuloma seen.

Note : All biopsy specimen will be stored for 15 (fifteen)days, block and slides for 5(five) years only from the time of receipt at the laboratory. No request ,for any of the above ,will be entertained after the due date.

Reference

- i) Rosai and Ackerman's Surgical Pathology.
- ii) Modern Surgical Pathology.

Gulshan Yadav, MD
Consultant Pathologist