

Patient Name	Mr. AMIT NAGPAL	Client Name	Pushpanjali Hospital	Specimen Received	10/06/19
Age/Sex	25 Years/Male	(Rewari)		Specimen Type	Tissue
Patient ID	011906100241			Collection Date	10/06/19
Specimen ID	MOLQ/B-1087/19			Report Date	14/06/19

SURGICAL PATHOLOGY REPORT

Pilonidal sinus with mass.

DIAGNOSIS

Non Specific Inflammation

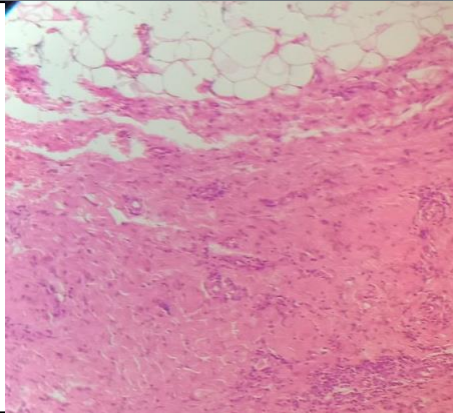

SPECIMEN

Pilonidal sinus with mass.

GROSS

Received 5x4cm greyish white tissue piece with skin attached.

Microscopy

Section examined shows fibrocollagenous tissue, blood vessels and mature adipose cells with inflammatory cells(lymphocyte, polymorphs).
No granuloma and no malignant cells seen.

Note : All biopsy specimen will be stored for 15 (fifteen)days, block and slides for 5(five) years only from the time of receipt at the laboratory. No request ,for any of the above ,will be entertained after the due date.

Reference

- i) Rosai and Ackerman's Surgical Pathology.
- ii) Modern Surgical Pathology.

Gulshan Yadav, MD
Consultant Pathologist