

Patient Name	SALEEMA	Client Name	Tantray Labs, Jammu & Kashmir	Specimen Received	01/06/19
Age/Sex	36 YRS/F			Specimen Type	Tissue
Patient ID	011906010335			Collection Date	01/06/19
Specimen ID	MOLQ/B-1035/19			Report Date	14/06/19

SURGICAL PATHOLOGY REPORT

Back side of swelling

DIAGNOSIS

Keratagenic cyst

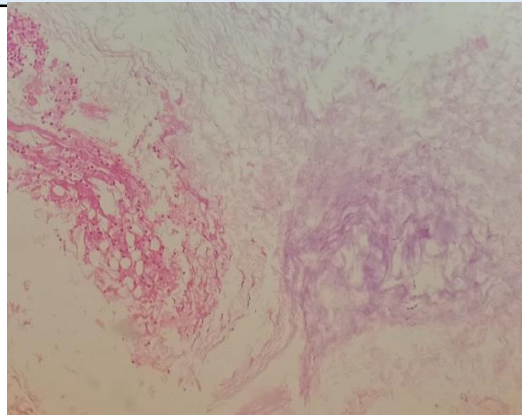

SPECIMEN

Back side of swelling

GROSS

Received 3x2cm greyish white tissue piece.

Microscopy

Section examined shows keratin flakes.
No granuloma and no malignant cells seen.

Note : All biopsy specimen will be stored for 15 (fifteen)days, block and slides for 5(five) years only from the time of receipt at the laboratory. No request ,for any of the above ,will be entertained after the due date.

Reference

- i) Rosai and Ackerman's Surgical Pathology.
- ii) Modern Surgical Pathology.

Gulshan Yadav, MD
Consultant Pathologist