

<b>Patient Name</b>	Mrs. KHAZIR MOHAMMAD 3004 HARIE	<b>Client Name</b>	Apollo Laboratories CC, Jammu & Kashmir	<b>Specimen Received</b>	31/05/19
<b>Age/Sex</b>	60 Years/Female	<b>Ordering Physician</b>	DR MIR MUSHTAQ MS	<b>Specimen Type</b>	Tissue
<b>Patient ID</b>	011905310261			<b>Collection Date</b>	31/05/19
<b>Specimen ID</b>	MOLQ/B-1031/19			<b>Report Date</b>	15/06/19

## SURGICAL PATHOLOGY REPORT

### Thigh swelling

#### DIAGNOSIS

**Hyperkeratotic lesion.**

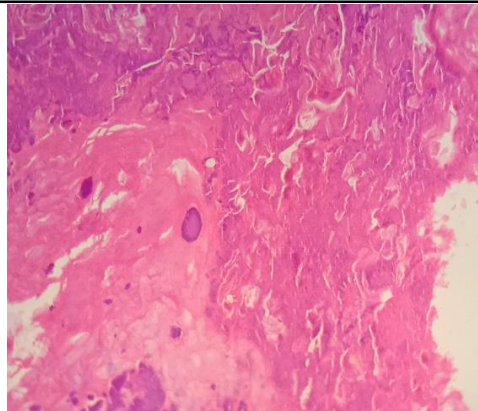

#### **SPECIMEN**

Thigh swelling

#### **GROSS**

Received 1x1cm greyish white tissue piece.

#### **Microscopy**

Section examined shows fibro collagenous tissue with hyperkeratosis with degenerated cells, inflammatory cells. No granuloma and no malignant cells seen.

**Note :** All biopsy specimen will be stored for 15 (fifteen)days, block and slides for 5(five) years only from the time of receipt at the laboratory. No request ,for any of the above ,will be entertained after the due date.

#### **Reference**

- i) Rosai and Ackerman's Surgical Pathology.
- ii) Modern Surgical Pathology.

**Gulshan Yadav, MD**  
Consultant Pathologist