

Patient Name	Mr. TOHID	Client Name	Galaxy Hospital, Palwal	Specimen Received	08/06/19
Age/Sex	22 Years/Male			Specimen Type	Tissue
Patient ID	011906090168			Collection Date	08/06/19
Specimen ID	MOLQ/B-1074/19			Report Date	12/06/19

SURGICAL PATHOLOGY REPORT

Abdominal lymph node.

DIAGNOSIS

Reactive Lymphadenitis.

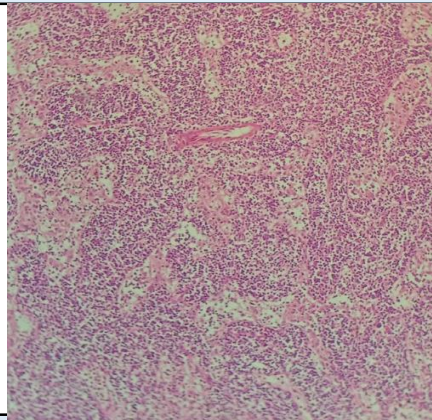

SPECIMEN

Abdominal lymph node.

GROSS

Received 1x0.5 cm greyish white tissue piece.

Microscopy

Section examined shows preserved lymphoid architectures with lymphoid having germinal center, lymphocytes and centrocytes.

Section also shows dilated sinus.

No granuloma and no malignant cells seen.

Note : All biopsy specimen will be stored for 15 (fifteen) days, block and slides for 5 (five) years only from the time of receipt at the laboratory. No request, for any of the above, will be entertained after the due date.

Reference

- i) Rosai and Ackerman's Surgical Pathology.
- ii) Modern Surgical Pathology.

Gulshan Yadav, MD
Consultant Pathologist