

Patient Name 29339	Mr. PARBHU DAYAL (Rewari)	Client Name Pushpanjali Hospital	Specimen Received 07/06/19
Age/Sex	70 Years/Male		Specimen Type Tissue
Patient ID	011906070235		Collection Date 07/06/19
Specimen ID	MOLQ/B-1064/19		Report Date 12/06/19

SURGICAL PATHOLOGY REPORT

TURP chips

DIAGNOSIS

BENIGN PROSTATIC HYPERPLASIA



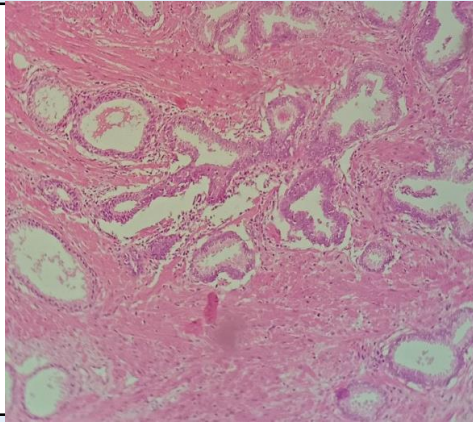

SPECIMEN

TURP chips

GROSS

Received multiple greyish white tissue piece measuring 2x3cm and weight 4 gram .

Microscopy

Section examined shows bilayered prostatic glands with columnar lining epithelium and with small round to oval nucleus surrounded by large number of fibrocollagenous tissue and mononuclear inflammatory cell.

Note : All biopsy specimen will be stored for 15 (fifteen)days, block and slides for 5(five) years only from the time of receipt at the laboratory. No request ,for any of the above ,will be entertained after the due date.

Reference

- i) Rosai and Ackerman's Surgical Pathology.
- ii) Modern Surgical Pathology.

Gulshan Yadav, MD
Consultant Pathologist