

Patient Name	Ms. SUNITA	Client Name	Civil Hospital Sec-10	Specimen Received	07/06/19
Age/Sex	24 Years/Female			Specimen Type	Tissue
Patient ID	011906070062			Collection Date	07/06/19
Specimen ID	MOLQ/B-1069/19			Report Date	12/06/19

SURGICAL PATHOLOGY REPORT

Right Breast Lump

DIAGNOSIS

Benign Breast Lesion.

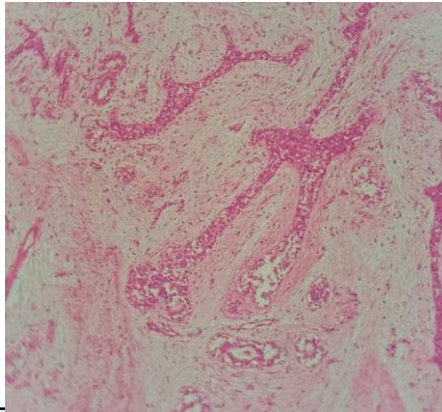

SPECIMEN

Right Breast Lump

GROSS

Received autolyzed 1x1.4cm greyish white tissue piece.

Microscopy

Section examined shows ducts with cuboidal epithelium with small round nucleus surrounded by fibro collagenous tissue. No granuloma seen. No malignant cells seen.

Note : All biopsy specimen will be stored for 15 (fifteen)days, block and slides for 5(five) years only from the time of receipt at the laboratory. No request ,for any of the above ,will be entertained after the due date.

Reference

- i) Rosai and Ackerman's Surgical Pathology.
- ii) Modern Surgical Pathology.



Gulshan Yadav, MD
Consultant Pathologist