

Patient Name	Mr. SHEIKH NISSAR	Client Name	Forever Labs, Jammu & Kashmir	Specimen Received	04/06/19
Age/Sex	30 Years/Male			Specimen Type	Tissue
Patient ID	011906040187			Collection Date	04/06/19
Specimen ID	MOLQ/B-1043/19			Report Date	12/06/19

SURGICAL PATHOLOGY REPORT

Right lung mass

DIAGNOSIS

Chronic Granulomatous Reaction

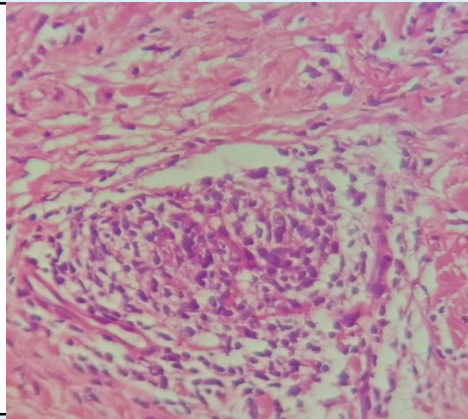

SPECIMEN

Right lung mass

GROSS

Received very tiny tissue piece.

Microscopy

1. Section examined shows fibro collagenous tissue ,blood vessels and carbon deposition. Section also shows groups of lymphocyte and histiocytes / epitheloid cells, non caseating granuloma in the sample received.

Note : All biopsy specimen will be stored for 15 (fifteen)days, block and slides for 5(five) years only from the time of receipt at the laboratory. No request ,for any of the above ,will be entertained after the due date.

Reference

- i) Rosai and Ackerman's Surgical Pathology.
- ii) Modern Surgical Pathology.



Gulshan Yadav, MD
Consultant Pathologist