

Patient Name Baby. INSHA FAROOQ 2980	Client Name Apollo Laboratories CC, Jammu & Kashmir	Specimen Received 29/05/2019
MUQAM		Specimen Type Tissue
Age/Sex 10 YRS/F		Collection Date 29/05/2019
Patient ID 011905290322		Report Date 13/06/2019
Specimen ID MOLQ/B-1011-19		

SURGICAL PATHOLOGY REPORT

Sublingual Glands

DIAGNOSIS

MUCOUS EXTRAVASATION CYST

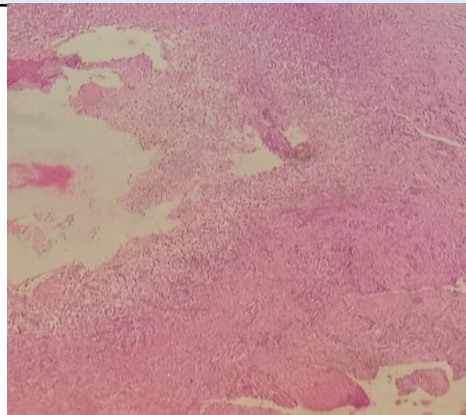

SPECIMEN

Sublingual Glands

GROSS

Received 1x2 cm greyish white tissue piece.

Microscopy

Section examined shows mucin pooling surrounded by mucinophages and granulation tissue response composed of lymphocytes and neutrophils. Presence of normal mixed salivary gland acini and muscle bundles.

Note : All biopsy specimen will be stored for 15 (fifteen)days, block and slides for 5(five) years only from the time of receipt at the laboratory. No request ,for any of the above ,will be entertained after the due date.

Reference

- i) Rosai and Ackerman's Surgical Pathology.
- ii) Modern Surgical Pathology.

Gulshan Yadav, MD
Consultant Pathologist