

Patient Name	Mr. M.SYED/KRALPORA	Specimen Received	24/05/2019
Age/Sex	17 YRS/M	Specimen Type	Tissue
Patient ID	011905240006	Client Name	Bandipora Collection Centre, Jammu & Kashmir
Specimen ID	MOLQ/B-962/19	Collection Date	24/06/2019
		Report Date	13/06/2019

SURGICAL PATHOLOGY REPORT

Rectal polyp

DIAGNOSIS

Inflammatory polyp.

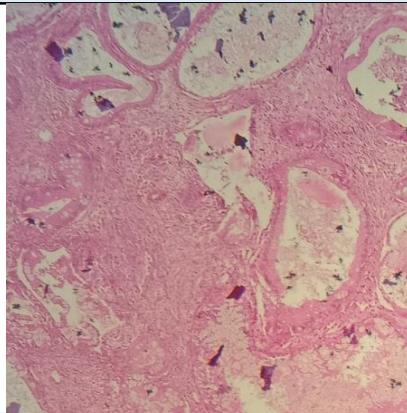

SPECIMEN

Rectal polyp

GROSS

Received 1x1cm greyish white tissue piece.

Microscopy

Section examined shows submucosal lining epithelium surrounding by fibro collagenous tissue and large number of inflammatory cells(Plasma cells, lymphocyte, polymorphs and eosinophils. No granuloma and no malignant cells seen.

Note : All biopsy specimen will be stored for 15 (fifteen)days, block and slides for 5(five) years only from the time of receipt at the laboratory. No request ,for any of the above ,will be entertained after the due date.

Reference

- i) Rosai and Ackerman's Surgical Pathology.
- ii) Modern Surgical Pathology.

Gulshan Yadav, MD
Consultant Pathologist