

Patient Name	UZAIR AHMAD/L.W	Client Name	Bandipora Collection Centre,	Specimen Received	24/05/2019
PORA		Jammu & Kashmir		Specimen Type	Tissue
Age/Sex	03 YRS/M			Collection Date	24/06/2019
Patient ID	011905240003			Report Date	13/06/2019
Specimen ID	MOLQ/B-959/19				

SURGICAL PATHOLOGY REPORT

Rectal polyp

DIAGNOSIS

Inflammatory polyp.

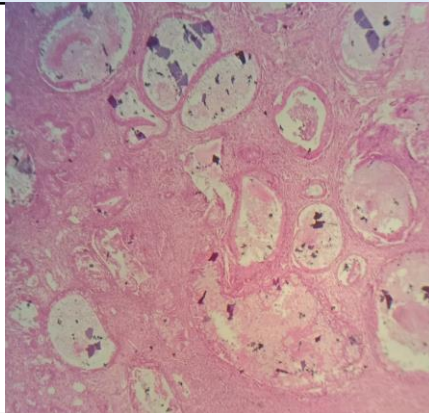

SPECIMEN

Rectal polyp

GROSS

Received 2x1cm greyish white tissue piece.

Microscopy

Section examined shows submucosal glands having columnar lining epithelium surrounding by fibro collagenous tissue and large number of inflammatory cells (Plasma cells, lymphocytes, polymorphs and eosinophils). No granuloma and no malignant cells seen.

Note : All biopsy specimen will be stored for 15 (fifteen)days, block and slides for 5(five) years only from the time of receipt at the laboratory. No request ,for any of the above ,will be entertained after the due date.

Reference

- i) Rosai and Ackerman's Surgical Pathology.
- ii) Modern Surgical Pathology.

**Gulshan Yadav, MD
Consultant Pathologist**