

Patient Name	Mrs. GEETA	Client Name	Gobind Hospital	Specimen Received	06/06/19
Age/Sex	35 Years/Female			Specimen Type	Tissue
Patient ID	011906060122			Collection Date	06/06/19
Specimen ID	MOLQ/B-1055/19			Report Date	11/06/19

SURGICAL PATHOLOGY REPORT

Vaginal cyst

DIAGNOSIS

Benign cystic lesion.

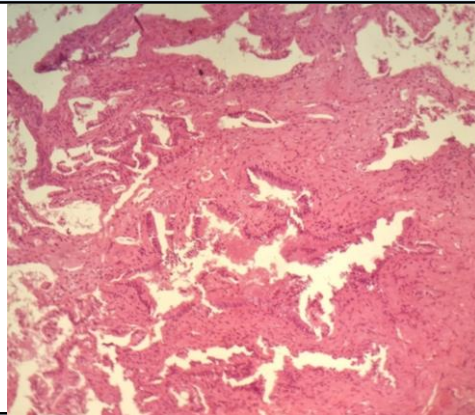

SPECIMEN

Vaginal cyst

GROSS

Received 2x1.9cm greyish white tissue piece cut section shows lumen.

Microscopy

Section examined shows fibro collagenous tissue and glands having cuboidal lining epithelium with small round nucleus with inflammatory cells.

No granuloma and no malignant cells

Note : All biopsy specimen will be stored for 15 (fifteen)days, block and slides for 5(five) years only from the time of receipt at the laboratory. No request ,for any of the above ,will be entertained after the due date.

Reference

- i) Rosai and Ackerman's Surgical Pathology.
- ii) Modern Surgical Pathology.

Gulshan Yadav, MD
Consultant Pathologist