

Patient Name	Mr. DAYANAND	Client Name	Pushpanjali Hospital (Rewari)	Specimen Received	05/06/19
Age/Sex	69 Years/Male			Specimen Type	Tissue
Patient ID	011906050224			Collection Date	05/06/19
Specimen ID	MOLQ/B-1046/19			Report Date	11/06/19

SURGICAL PATHOLOGY REPORT

TURP chips

DIAGNOSIS

Metastatic adenocarcinoma.

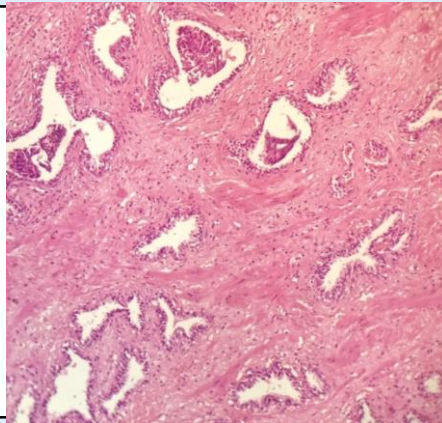

SPECIMEN

TURP chips

GROSS

Received multiple greyish white tissue piece measuring 3x2cm in aggregate weigh 5 gram.

Microscopy

Section examined shows glands with large round nucleus with anisonucleosis and predominantly nuclei surrounded by fibro collagenous tissue. section also shows bilayered prostatic glands and inflammatory cells.

Note : All biopsy specimen will be stored for 15 (fifteen)days, block and slides for 5(five) years only from the time of receipt at the laboratory. No request ,for any of the above ,will be entertained after the due date.

Reference

- i) Rosai and Ackerman's Surgical Pathology.
- ii) Modern Surgical Pathology.

Gulshan Yadav, MD
Consultant Pathologist