

Patient Name	Mrs. POOJA	Client Name	Shri Balaji Multispeciality Hospital-	Specimen Received	03/06/19
Age/Sex	36 Years/Female	Gurgaon		Specimen Type	Tissue
Patient ID	011906030148			Collection Date	03/06/19
Specimen ID	MOLQ/B-1037/19			Report Date	11/06/19

SURGICAL PATHOLOGY REPORT

Uterus

DIAGNOSIS

Simple hyperplasia without atypia.

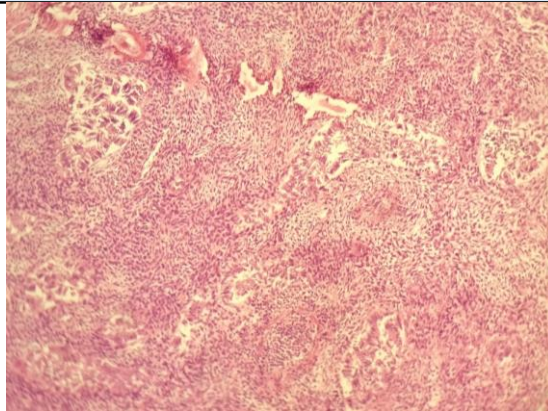

SPECIMEN

Uterus

GROSS

Received 11x4.5cm uterus with cervix and ovarian cyst measuring 4x4.5cm ovary cut section shows blood clot.

Microscopy

Section examined shows
 Endometrium with proliferative phase with cystically dilated.
 Myometrium with muscle bundles.
 Cervix with mononuclear inflammatory cells.
 Ovary with hemorrhagic cyst and tube unremarkable.

Note : All biopsy specimen will be stored for 15 (fifteen)days, block and slides for 5(five) years only from the time of receipt at the laboratory. No request ,for any of the above ,will be entertained after the due date.

Reference

- i) Rosai and Ackerman's Surgical Pathology.
- ii) Modern Surgical Pathology.

Gulshan Yadav, MD
Consultant Pathologist