

Patient Name	Mrs. PUSHPA	Client Name	Dr. Sharma Diagnostics	Specimen Received	29/05/19
Age/Sex	30 YRS/F	(Palwal)		Specimen Type	Tissue
Patient ID	011905280344	Ref. Doctor	VARDAN NURSING HOME	Collection Date	29/05/19
Specimen ID	MOLQ/B-1003-19			Report Date	03/06/19

SURGICAL PATHOLOGY REPORT

Right Labia Minora Cyst

DIAGNOSIS

BENIGN CYSTIC LESION.

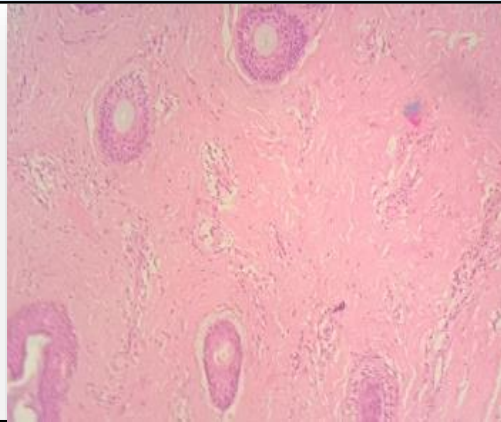

SPECIMEN

Right Labia Minora Cyst

GROSS

Received 2x2 cm cystic tissue piece. Cut section shows clear fluid.

Microscopy

Section examined shows squamous lining epithelium having small round nucleus. Deeper tissue shows fibrocollagenous tissue with cuboidal lining epithelium. No granuloma and no malignant cells seen.

Note : All biopsy specimen will be stored for 15 (fifteen)days, block and slides for 5(five) years only from the time of receipt at the laboratory. No request ,for any of the above ,will be entertained after the due date.

Reference

- i) Rosai and Ackerman's Surgical Pathology.
- ii) Modern Surgical Pathology.

Gulshan Yadav, MD
Consultant Pathologist