

Patient Name	Ms. TASLEEMA / SPN	Client Name	Patients Care Clinical	Specimen Received	23/05/19
Age/Sex	34 YRS/F		Laboratory, Jammu & Kashmir	Specimen Type	Tissue
Patient ID	011905220311	Ref. Doctor	SARA DGO	Collection Date	23/05/19
Specimen ID	MOLQ/B-944/19			Report Date	03/06/19

SURGICAL PATHOLOGY REPORT

Missed Abortion

DIAGNOSIS

Kindly Co-relate clinically and radiologically and beta HCG finding

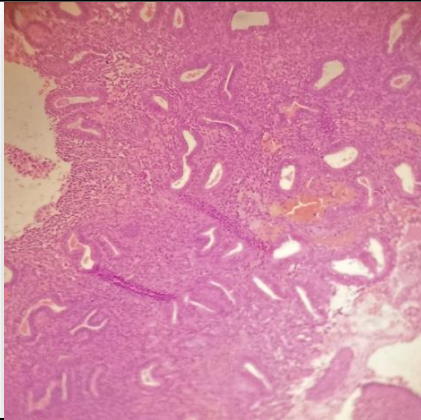

SPECIMEN

Missed Abortion

GROSS

Received multiple greyish white tissue piece.

Microscopy

Section examined shows small endometrial glands with stromal cells glands shows columnar lining epithelium with round to oval nucleus and vacuoles no trophoblastic cells. No granuloma and no malignant cells seen.

Note : All biopsy specimen will be stored for 15 (fifteen)days, block and slides for 5(five) years only from the time of receipt at the laboratory. No request ,for any of the above ,will be entertained after the due date.

Reference

- i) Rosai and Ackerman's Surgical Pathology.
- ii) Modern Surgical Pathology.

Gulshan Yadav, MD
Consultant Pathologist