

Shane
Masih



BA Continuum India Pvt. Ltd.
A network subsidiary of Bank of America Corporation

© 2009
100097

We're better when
we're connected®

Deliver together
Act responsibly
Realize the power of our people
Trust the team

1652510

In case of emergency:

11101551476-1

India SOACC	1.800.3000.3939
APAC SOACC	+65.6678.3939
Americas SOACC	+1.704.388.4685
EMEA SOACC	+44.20.7995.5555

BA Continuum India Pvt. Ltd.
A network subsidiary of Bank of America Corporation

CERTIFICATE OF MEDICAL FITNESS

This is to certify that I have conducted the clinical examination

of Shane Prakash Masih on _____

After reviewing the medical history and on clinical examination it has been found that he/she is

• Medically Fit

• Fit with restrictions/recommendations

Though following restrictions have been revealed, in my opinion, these are not impediments to the job.

1. Sr I L.V. Diastolic Dysfunction

2. Small simple cyst (R) Kidney

3. _____

However the employee should follow the advice/medication that has been communicated to him/her.

Review after 6 m

• Currently Unfit.

Review after _____ recommended

• Unfit

Dr. AKC
Medical Officer
The Apollo Clinic, (Location)

This certificate is not meant for medico-legal purposes

Dr. ASHOK K. GUPTA
MBBS, MD
Consulting Physician
Regd. No. 7513 (HMC)



विवेकानन्द आरोग्य केन्द्र

466 P, सेक्टर 12 A, नजदीक माधव भवन, गुरुग्राम
(भारत विकास परिषद् महाराणा प्रताप न्यास, गुरुग्राम द्वारा संचालित)



उपलब्ध ओ.पी.डी. सुविधाएँ

- हृदय रोग चिकित्सा
(Cardiology)
- बाल एवं भ्रूण रोग चिकित्सा
(Paediatrics & Fetal Medicine)
- बाल रोग चिकित्सा
(Paediatrics)
- स्त्री रोग चिकित्सा
(Gynaecology)
- हड्डी रोग चिकित्सा
(Orthopaedics)
- दन्त चिकित्सा
(Dental Care)
- सामान्य चिकित्सा
(General Physician)
- फिजियोथैरेपी
(Physiotherapy)
- चर्म रोग चिकित्सा
(Dermatology)
- मूत्र रोग चिकित्सा
(Urology)
- गुर्दा रोग चिकित्सा
(Nephrology)

उपलब्ध जाँच

- डायलिसिस (Dialysis)
- अल्ट्रासाउण्ड (Ultrasound)
- ईको (Echo)
- स्ट्रेस ईको (Stress Echo)
- टी.एम.टी. (T.M.T.)
- पी.एफ.टी. (Lung Function Test)
- ई.सी.जी. (E.C.G.)
- ई.ई.जी. (E.E.G.)
- एक्स-रे (X-Ray)
- मैमोग्राफी (Mammography)
- ओ.पी.जी. (Dental X-Ray)
- हॉल्टर टेस्ट (Holter Test)

Ref. No.:.....

Date:.....

Name of patient: Mr. Shane Prakash M	Age: 41	M/F: M
Consultant:	Speciality: Package	
MR No : MR007843	Visit No: OP016405	Date: 01-06-2019

HTL 5'9"
WT 69 kg
PA 72 / ml
BP 120 / 84 mmHg
Chest
CVS / N-F
Abd / -

Not for Medico Legal Purpose

खून एवं मल-मूत्र की जाँच NABL द्वारा मान्यता प्राप्त MoIQ लैब द्वारा की जाती है।

सम्पर्क सूत्र: 0124-2224102 / 103 / 104 | Mob.: 8683061905, 8683061906

ओ.पी.डी. पर्ची का शुल्क केवल तीन दिन के लिए मान्य रहेगा।

Radiology Report

Name : Mr. Shane Prakash Masih
Age/Gender : 41 Y/M
Prescribed Doctor : Self

MR No : MR007843
Visit ID : OP016405
Report Date : 01-06-2019 13:01

Ultrasound

USG EXAMINATION : WHOLE ABDOMEN

Liver shows normal shape and size with homogenous echo texture. Intrahepatic biliary radicals are not dilated. No focal lesion is seen. **Portal Vein** shows normal calibre.

Gall bladder shows physiological distension and normal wall thickness. No calculus or mass is seen in the lumen.

CBD is normal in diameter. No calculus is seen

Pancreas is normal in size, shape and echo texture.

Spleen is normal in shape, size and echo texture.

Right kidney show normal shape & size. Cortico-medullary differentiation is maintained. Right kidney show no calculus or hydronephrosis.

Left kidney show normal shape & size. Cortico-medullary differentiation is maintained. **Anechoic cyst measuring approx. 17 x 14mm is seen in the upper pole of left kidney.** Left kidney show no calculus or hydronephrosis.

No free fluid is seen in the intra-peritoneal cavity. No evidence of mesenteric lymphadenopathy is seen.

Urinary bladder is normal in shape, size and wall thickness. No mass or calculus is seen.

Prostate is normal in shape, size & echo texture. Volume of prostate is 13.5cc.

IMP : Small left renal simple cortical cyst.

Adv:- Clinical correlation and follow up.


Dr. Pawan Joon
MD (Radio- diagnosis)



विवेकानन्द आरोग्य केन्द्र

डायग्नोस्टिक, डायग्नोस्टिक एवं ओ.पी.डी.
भारत विकास परिषद्, महाशय्या प्रताप न्यास द्वारा संचालित



Radiology Report

Name : Mr. Shane Prakash Masih
Age/Gender : 41 Y/M
Prescribed Doctor : Self

MR No : MR007843
Visit ID : OP016405
Report Date : 03-06-2019 13:56

X-Ray

X-RAY CHEST PA VIEW

Bilateral lung fields appears to be clear. No obvious pulmonary parenchymal lesion is seen.

Trachea is central.

Cardiac configuration appears to be normal with normal cardio-thoracic ratio.

Both costo phrenic angles and domes of diaphragm are normal.

Visualized soft tissue and bony thoracic cage appears to be normal.

PLEASE CORRELATE CLINICALLY.


DR. PAWAN JOON
MD (Radio-diagnosis)



विवेकानन्द आरोग्य केन्द्र

466 P, सेक्टर 12 A, नजदीक माधव भवन, गुरुग्राम
(भारत विकास परिषद् महाराणा प्रताप न्यास, गुरुग्राम द्वारा संचालित)



Ref. No.:.....

Date:.....

TRANSTHORACIC ECHO-DOPPLER REPORT

Name - MR Shane Prakash
Regn No. - 07843
Diagnosis - ECHOCARDIOGRAPHY

Age/Sex 41 YEARS MALE
Date -01/06/2019
OPD NO.- 016405

M-Mode/2 -D Description:

- Left Ventricle: No LVRWMA seen, normal LVEF=55%
Left Atrium : It is normal sized.
Right Atrium: It is normal sized.
Right Ventricle: It is normal sized. RV systolic function normal.
Aortic Valve : Aortic cusps normal.
Mitral Valve: It opens normally.
Tricuspid Valve: It appears normal.
Pulmonic Valve: its appears normal.
Main Pulmonary artery& its branches: Appear Normal.
Pericardium: There is no pericardial effusion.
Inter atrial septum: It is intact
Inter ventricular Septum: It is intact.
IVC: Normal size & respiratory variability.

Measurement (mm)

LEFT HEART			RIGHT HEART		
	Observed values (mm)	Normal values		Observed values (mm)	Normal values
Aortic root	37	20-36 (22mm/m2)	IVC size	13	17-24 mm
Aortic valve opening	19	15- 26(mm/m2)	IVC respiratory variability	normal	>50%
La size	28	19- 40(mm/m2)	RA size	normal	<18cm2



विवेकानन्द आरोग्य केन्द्र

466 P, सेक्टर 12 A, नजदीक माधव भवन, गुरुग्राम
(भारत विकास परिषद् महाराणा प्रताप न्यास, गुरुग्राम द्वारा संचालित)



Ref. No.:.....

Date:.....

LA volume index (ml/m ²)		<34ml/m ²		-	
LVID(D)	41	(ED=37-56)	RV basal	-	24-42mm
LVID(S)	28		RV mid cavity	-	20-35mm
IVS(D)	10	(ED=6-12)	RV longitudinal	-	56-86mm
IVS(S)	13		RVOT PROXIMAL	-	18-33mm
PW(D)	10	ED=(5-10)	RVTDI	21	>12cm/sec
PW(S)	13		RV free wall thickness	-	<5mm
LVEF (%)	55%	55%-80%	RVEF	normal	>44%

Doppler velocities (cm/sec)

Aortic valve		Pulmonary valve		
Max/Mean velocity cm/sec	130	Max velocity	normal	
Max / PG	mmHg	Max PG	-	
Mitral valve		Tricuspid valve		
E cm/sec	58	Max PG =	Max Velocity cm/sec	206
A cm/sec	68	Max Velocity =	E/A (0.8 -2.1)	-
DT	-	Max PG =	E/E(>6)	-
E/E'	10	Mean Velocity =	S, Velocity(10 cm ² /sec)	-

Regurgitation

MR		TR	
Severity	Trivial		Mild
VC (mm)		VC (mm)	
ERO (mm)			
RV (ml)			
Max velocity		RVSP	~ 20mmHg

सम्पर्क सूत्र: 0124-2224102 / 103 / 104 | Mob.: 8683061905, 8683061906

"Not for Medico Legal Purpose"



विवेकानन्द आरोग्य केन्द्र

466 P, सेक्टर 12 A, नजदीक माधव भवन, गुरुग्राम
(भारत विकास परिषद् महाराणा प्रताप न्यास, गुरुग्राम द्वारा संचालित)



Ref. No.:.....

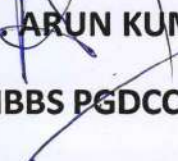
Date:.....

AR		PR	
Severity	nil	Severity	nil
PHT (m sec)			
VC (mm)			

Final Interpretation

Study done at HR of 77 beats per minute.

1. No LVRWMA seen, normal LVEF=55% seen.
2. Rest CCD normal.
3. Trivial MR, Mild TR (RVSP~ 20mmHg), RV function normal present.
4. MIP- Grade 1 Diastolic dysfunction
5. Aortic cusps normal, nil AR seen. Peak Aortic Velocity around 130 cm/sec.
6. IVC NORMAL and respiratory variability >50% Present.
7. No I/C Clot / no Vegetation / no PE seen.


DR. ARUN KUMAR GARG
(MBBS PGDCC FNIC FICC)
(CLINICAL CARDIOLOGIST)