

उपलब्ध ओ.पी.डी. सुविधाएँ

- हृदय रोग चिकित्सा (Cardiology)
- बाल एवं भ्रूण रोग चिकित्सा (Paediatrics & Fetal Medicine)
- बाल रोग चिकित्सा (Paediatrics)
- स्त्री रोग चिकित्सा (Gynaecology)
- हड्डी रोग चिकित्सा (Orthopaedics)
- दन्त चिकित्सा (Dental Care)
- सामान्य चिकित्सा (General Physician)
- फिजियोथेरेपी (Physiotherapy)
- चर्म रोग चिकित्सा (Dermatology)
- मूत्र रोग चिकित्सा (Urology)
- गुदा रोग चिकित्सा (Nephrology)

उपलब्ध जाँच

- डायलिसिस (Dialysis)
- अल्ट्रासाउण्ड (Ultrasound)
- ईको (Echo)
- स्ट्रेस ईको (Stress Echo)
- टी.एम.टी. (T.M.T.)
- पी.एफ.टी. (Lung Function Test)
- ई.सी.जी. (E.C.G.)
- ई.ई.जी. (E.E.G.)
- एक्स-रे (X-Ray)
- मैमोग्राफी (Mammography)
- ओ.पी.जी. (Dental X-Ray)
- हॉल्टर टेस्ट (Holter Test)

Ref. No.....

Date:.....

Name of patient: Mr. Vinkal	Age: 35	M/F: M
Consultant:	Speciality: Package	
MR No : MR006464	Visit No: OP013249	Date: 04-05-2019

H/o Dys-hyperlipidaemia.
Poor Sleep

Wt = 73.4 kg
HT = 5'10"
PR = 78/100 R/P
BP = 117/80 mm Hg

Chest
Cvs
Kid

[Signature]

TMT - N
HSG - N

Not for Medico Legal Purpose

खून एवं मल-मूत्र की जाँच NABL द्वारा मान्यता प्राप्त MoIQ लैब द्वारा की जाती है।

सम्पर्क सूत्र: 0124-2224102 / 103 / 104 | Mob.: 8683061905, 8683061906

ओ.पी.डी. पर्ची का शुल्क केवल तीन दिन के लिए मान्य रहेगा।

Radiology Report

Name : Mr. Vinkal
Age/Gender : 35 Y/M
Prescribed Doctor : Self

MR No : MR006464
Visit ID : OP013249
Report Date : 04-05-2019 11:01

Ultrasound

USG EXAMINATION : WHOLE ABDOMEN

Liver shows normal shape and size with homogenous echo texture. Intrahepatic biliary radicals are not dilated. No focal lesion is seen. **Portal Vein** shows normal calibre.

Gall bladder shows physiological distension and normal wall thickness. No calculus or mass is seen in the lumen.

CBD is normal in diameter. No calculus is seen

Pancreas is normal in size, shape and echo texture.

Spleen is normal in shape, size and echo texture.

Right kidney show normal shape & size. Cortico-medullary differentiation is maintained. Right kidney show no calculus or hydronephrosis. Right kidney measures 104 x 47mm.

Left kidney show normal shape & size. Cortico-medullary upper differentiation is maintained. Left kidney show no calculus or hydronephrosis. Left kidney measures 104 x 46mm.

No free fluid is seen in the intra-peritoneal cavity. No evidence of mesenteric lymphadenopathy is seen.

Urinary bladder is over distended and is normal in shape, size and wall thickness. No mass or calculus is seen.

Prostate is normal in shape, size & echo texture. Volume of prostate is 18.7cc.

IMP: Normal study.

PLEASE CORRELATE CLINICALLY.


Dr. Pawan Joon
MD (Radio-diagnosis)

Radiology Report

Name : Mr. Vinkal
Age/Gender : 35 Y/M
Prescribed Doctor : Self

MR No : MR006464
Visit ID : OP013249
Report Date : 04-05-2019 15:50

X-Ray

X-RAY CHEST PA VIEW

Bilateral lung fields appears to be clear. No obvious pulmonary parenchymal lesion is seen.


Right hilum is prominent as compared to left side.

Cardiac configuration appears to be normal with normal cardio-thoracic ratio.

Both costo phrenic angles and domes of diaphragm are normal.

Visualized soft tissue and bony thoracic cage appears to be normal.

KINDLY CLINICAL CORRELATION.


DR. PAWAN JOON
MD (Radio-diagnosis)

VIVEKANAND AROGY KENDRA HOSPITAL

Patient Details

 Name: Vinkal ID: 006464
 Age: 35 y
 Clinical History: nil

Date: 04-May-19

Time: 12:53:37 PM

Sex: M

Height: 172 cms

Weight: 70 Kgs

Medications: nil

Test Details

Protocol: Bruce

Pr.MHR: 185 bpm

THR: 157 (85 % of Pr.MHR) bpm

Total Exec. Time: 11 m 20 s

Max. HR: 165 (89% of Pr.MHR)bpm

Max. Mets: 13.50

Max. BP: 130 / 84 mmHg

Max. BP x HR: 21450 mmHg/min

Min. BP x HR: 5680 mmHg/min

Test Termination Criteria: THR achieved

Protocol Details

Stage Name	Stage Time (min : sec)	Mets	Speed (mph)	Grade (%)	Heart Rate (bpm)	Max. BP (mm/Hg)	Max. ST Level (mm)	Max. ST Slope (mV/s)
Supine	0 : 18	1.0	0	0	74	120 / 80	-1.49 aVR	3.89 V3
Standing	0 : 7	1.0	0	0	71	120 / 80	-1.49 aVR	3.18 V3
Hyperventilation	0 : 2	1.0	0	0	71	120 / 80	-1.49 aVR	3.18 V3
1	3 : 0	4.6	1.7	10	92	122 / 80	-1.49 aVR	4.25 V3
2	3 : 0	7.0	2.5	12	110	122 / 80	-1.70 aVR	5.31 V3
3	3 : 0	10.2	3.4	14	134	128 / 84	-1.91 III	4.60 V3
Peak Ex	2 : 20	13.5	4.2	16	165	130 / 84	-4.46 III	4.25 V3
Recovery(1)	1 : 0	1.8	1	0	142	130 / 84	-3.61 aVF	4.95 V2
Recovery(2)	1 : 0	1.0	0	0	110	126 / 80	-1.06 aVR	5.66 V3
Recovery(3)	1 : 0	1.0	0	0	108	126 / 80	-1.06 aVR	4.60 V2
Recovery(4)	0 : 6	1.0	0	0	105	126 / 80	-1.06 aVR	2.83 V2



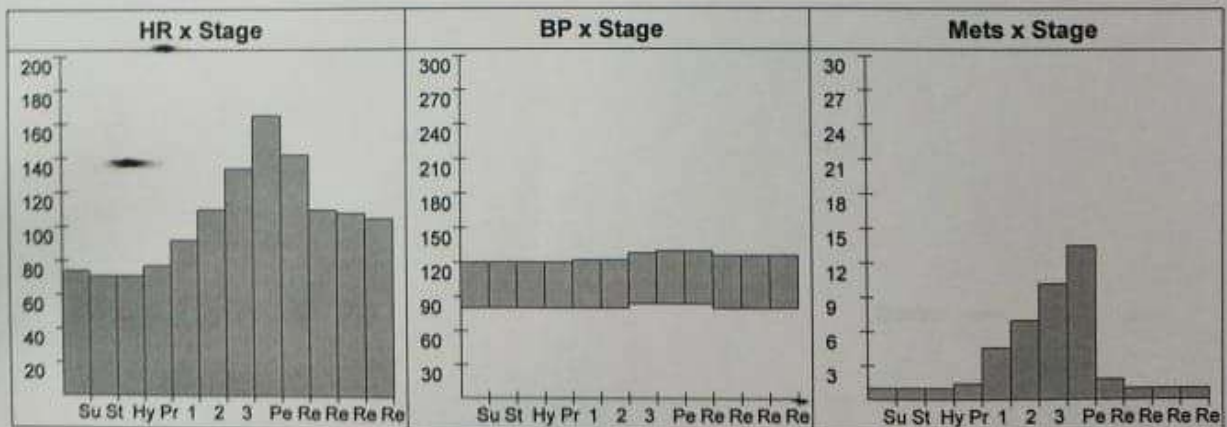

VIVEKANAND AROGY KENDRA HOSPITAL

Patient Details **Date:** 04-May-19 **Time:** 12:53:37 PM
Name: Vinkal ID: 006464
Age: 35 y **Sex:** M **Height:** 172 cms **Weight:** 70 Kgs

Interpretation

No significant ST-T changes during TMT study.
TMT is negative for reversible myocardial ischaemia with good exercise capacity.
Correlate clinically



Ref. Doctor: _____

Doctor: _____

(Summary Report edited by user)