

Patient Name	Mrs. KOIL DEVI 31988	Client Name	Pushpanjali Hospital	Specimen Received	31/05/19
Age/Sex	59 Years/Female	(Rewari)		Specimen Type	Tissue
Patient ID	011905310299	Client Code	MolQ1789CM	Collection Date	31/05/19
Specimen ID	MOLQ/B-1024/19	Ref. Doctor	DR.RACHNA	Report Date	03/06/19

SURGICAL PATHOLOGY REPORT

Uterus

DIAGNOSIS

Leiomyoma

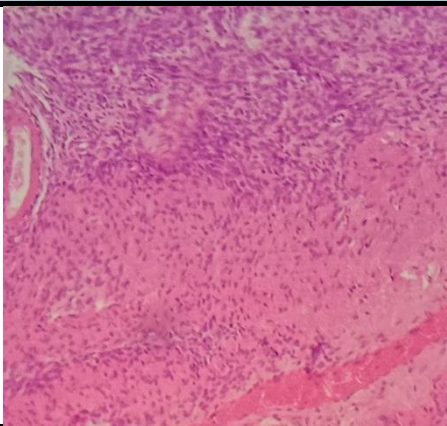

SPECIMEN

Uterus

GROSS

Received 10x4.8cm uterus with cervix with bilateral adnexa ovary measuring 3x2cm 3x3cm cut section shows multiple fibroid measuring 4x3,3x3cm .

Microscopy

Section examined shows
 Endometrium with proliferative phase.
 Myometrium with muscle bundles.
 Cervix with mononuclear inflammatory cells.
 Fibroid with interlacing muscle bundles.
 Ovary and tube unremarkable.
 Other ovary and tube unremarkable.

Note : All biopsy specimen will be stored for 15 (fifteen)days, block and slides for 5(five) years only from the time of receipt at the laboratory. No request ,for any of the above ,will be entertained after the due date.

Reference

- i) Rosai and Ackerman's Surgical Pathology.
- ii) Modern Surgical Pathology.

Gulshan Yadav, MD
Consultant Pathologist