Patient Name	Mrs. MITHESH	Client Name	Uttam Diagnostics, Agra	Specimen Received	31/05/19
Age/Sex	45 Years/Female	Client Code	MolQ1359CM	Specimen Type	Tissue
Patient ID	011905310011	Ref. Doctor		Collection Date	31/05/19
Specimen ID	MOLQ/B-1020/19			Report Date	03/06/19

SURGICAL PATHOLOGY REPORT

Gall bladder

DIAGNOSIS

CHOLECYSTITIS WITH CHOLELITHIASIS

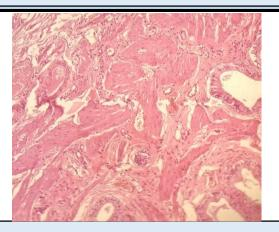

SPECIMEN Gall bladder

GROSS

Received 6.5x3.9cm long gall bladder cut section shows stones.

Microscopy

Section examined shows ulcerative mucosa and rokitansky aschoff sinus (irregularly shaped tubular structures lined by cuboidal lining epithelium with round to oval nucleus) with fibro collagenous tissue and inflammatory cells (lymphocytes).

Note : All biopsy specimen will be stored for 15 (fifteen)days, block and slides for 5(five) years only from the time of receipt at the laboratory. No request ,for any of the above ,will be entertained after the due date.

Reference i) Rosai and Ackerman's Surgical Pathology. ii) Modern Surgical Pathology.

Gulshan Yadav, MD Consultant Pathologist

Report generated at MolQ Laboratory, Gurgaon