

Patient Name	Ms. HAJIRA BGM /GURAIZ	Client Name	Bandipora Collection	Specimen Received	28/05/19
Age/Sex	40 Years/Female		Centre, Jammu & Kashmir	Specimen Type	Tissue
Patient ID	011905280421		Bandipora	Collection Date	28/05/19
Specimen ID	MOLQ/B-999/19	Client Code	MolQ1929P	Report Date	03/06/19

Ref. Doctor HEALTH CREASWT

SURGICAL PATHOLOGY REPORT

Uterus

DIAGNOSIS

Chronic Cervicitis.

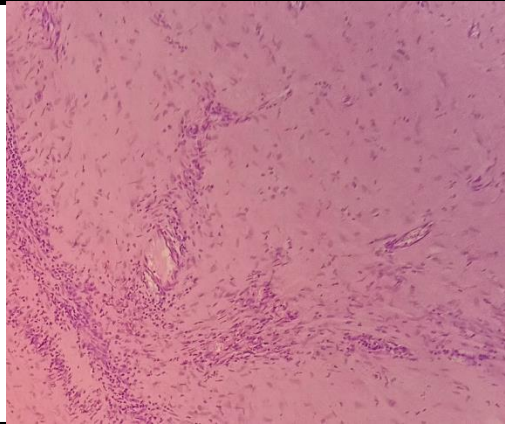

SPECIMEN

Uterus

GROSS

Received 10.5x4.8cm uterus with cervix with bilateral adnexa ovary measuring 3.6x2.1cm and 2.1x2.8cm small cyst.

Microscopy

Section examined shows
Endometrium with proliferative phase.
Myometrium with muscle bundles.
Cervix with mononuclear inflammatory cells.
Ovary and tube unremarkable.
Other ovary with simple cyst and tube unremarkable.

Note : All biopsy specimen will be stored for 15 (fifteen) days, block and slides for 5 (five) years only from the time of receipt at the laboratory. No request, for any of the above, will be entertained after the due date.

Reference

- Rosai and Ackerman's Surgical Pathology.
- Modern Surgical Pathology.



Gulshan Yadav, MD
Consultant Pathologist