

Patient Name /DACHIGAM	Ms. ZIYA BGN	Client Name	Bandipora Collection Centre, Jammu & Kashmir	Specimen Received	29/05/19
Age/Sex	50 Years/Female		Bandipora	Specimen Type	Tissue
Patient ID	011905280419	Client Code	MolQ1929P	Collection Date	29/05/19
Specimen ID	MOLQ/B-998/19	Ref. Doctor	HEALTH CREASWT	Report Date	03/06/19

SURGICAL PATHOLOGY REPORT

Gall bladder

DIAGNOSIS

CHOLECYSTITIS WITH CHOLELITHIASIS

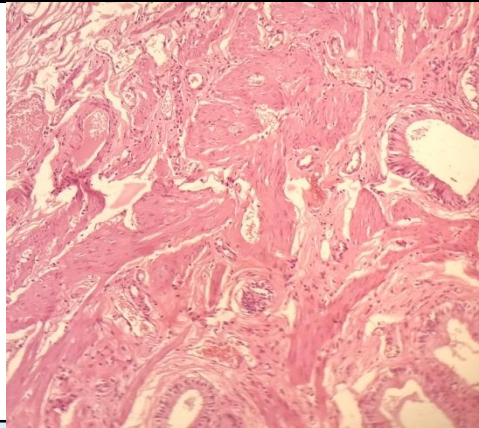

SPECIMEN
Gall bladder

GROSS
Received 6.5x2.8cm long gallbladder cut section shows.

Microscopy

Section examined shows ulcerative mucosa and rokitansky aschoff sinus (irregularly shaped tubular structures lined by cuboidal lining epithelium with round to oval nucleus) with fibro collagenous tissue and inflammatory cells (lymphocytes).

Note : All biopsy specimen will be stored for 15 (fifteen)days, block and slides for 5(five) years only from the time of receipt at the laboratory. No request ,for any of the above ,will be entertained after the due date.

Reference

- i) Rosai and Ackerman's Surgical Pathology.
- ii) Modern Surgical Pathology.


Gulshan Yadav, MD
Consultant Pathologist