

Patient Name	Mr. UMAR FAROOQ 386	Client Name	Apollo Laboratories CC, Jammu & Kashmir	Specimen Received	28/05/19
DARPORA		Client Code	MolQ1961P	Specimen Type	Tissue
Age/Sex	18 Years/Male	Ref. Doctor	DR MUKHTAR AH MS	Collection Date	28/05/19
Patient ID	011905280362			Report Date	03/06/19
Specimen ID	MOLQ/B-996/19				

SURGICAL PATHOLOGY REPORT

Swelling of right arm

DIAGNOSIS

Lipoma

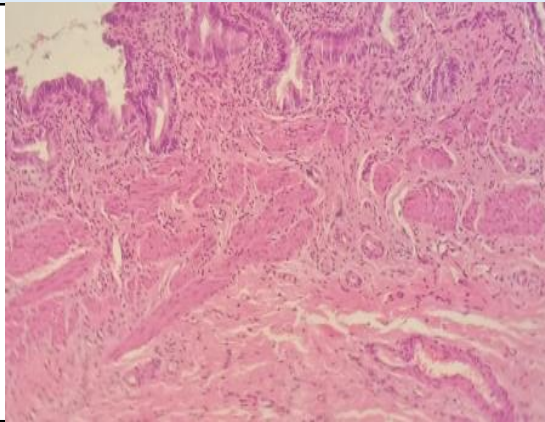

SPECIMEN

Swelling of right arm

GROSS

Received two greyish white tissue piece measuring 3x3,2x2cm .

Microscopy

Section examined shows mature adipose cells with fibocollagenous tissue and few inflammatory cells. No malignant and no granuloma seen.

Note : All biopsy specimen will be stored for 15 (fifteen)days, block and slides for 5(five) years only from the time of receipt at the laboratory. No request ,for any of the above ,will be entertained after the due date.

Reference

- i) Rosai and Ackerman's Surgical Pathology.
- ii) Modern Surgical Pathology.

Gulshan Yadav, MD
Consultant Pathologist