

Patient Name	Mrs. HEMLATA	Client Name	Uttam Diagnostics, Agra	Specimen Received	28/05/2019
Age/Sex	42 Years/Female	Client Code	MolQ1359CM	Specimen Type	Tissue
Patient ID	011905280005	Ref. Doctor		Collection Date	28/05/2019
Specimen ID	MOLQ/B-986/19			Report Date	03/06/2019

SURGICAL PATHOLOGY REPORT

Uterus

DIAGNOSIS

Leiomyoma

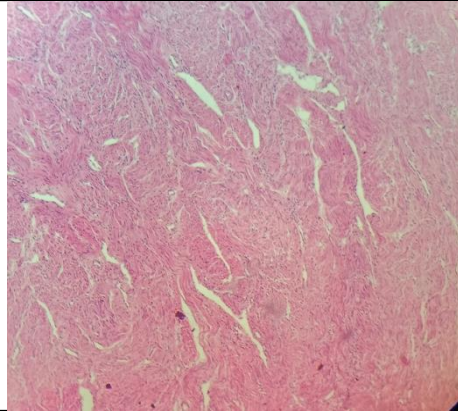

SPECIMEN

Uterus

GROSS

Received 10x4.8cm uterus with cervix with bilater5la adnexa cut section shows 1x1cm fibroid ovary measuring 3x2.5cm with small cyst and other ovary measuring 3x2.8cm.

Microscopy

Section examined shows
 Endometrium with muscle bundles.
 Myometrium with muscles bundles.
 Cervix with mononuclear inflammatory cells seen.
 Fibroid with interlacing muscle bundles.
 Ovary with simple cyst and tube unremarkable.
 Other ovary with luteal cyst and tube unremarkable

Note : All biopsy specimen will be stored for 15 (fifteen)days, block and slides for 5(five) years only from the time of receipt at the laboratory. No request ,for any of the above ,will be entertained after the due date.

Reference

- i) Rosai and Ackerman's Surgical Pathology.
- ii) Modern Surgical Pathology.

Gulshan Yadav, MD
Consultant Pathologist