

Patient Name	Mrs. SABIA /MANIGAM	Client Name	Patients Care Clinical	Specimen Received	25/05/19
Age/Sex	34 Years/Female		Laboratory, Jammu & Kashmir	Specimen Type	Tissue
Patient ID	011905230197	Client Code	MolQ1839P	Collection Date	25/05/19
Specimen ID	MOLQ/B-955/19	Ref. Doctor	SARA DGO	Report Date	29/05/19

SURGICAL PATHOLOGY REPORT

Uterus

DIAGNOSIS

Dermoid cyst.

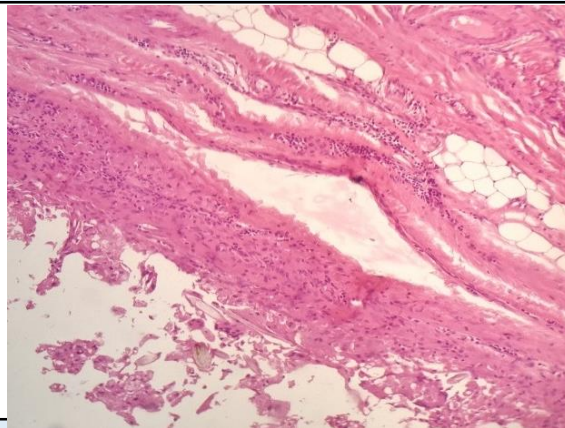

SPECIMEN

Uterus

GROSS

Received 10x4.5cm uterus with cervix with bilateral adnexa ovary measuring 5x3,5x4cm already cut open with necrotic material in one ovary other ovary multiple cyst.

Microscopy

Section examined shows
 Endometrium with proliferative phase.
 Myometrium with muscle bundles.
 Cervix with mononuclear inflammatory cells.
 Ovary with dermoid cyst and tube unremarkable.
 Other ovary with simple cyst and tube unremarkable.

Note : All biopsy specimen will be stored for 15 (fifteen) days, block and slides for 5 (five) years only from the time of receipt at the laboratory. No request, for any of the above, will be entertained after the due date.

Reference

- i) Rosai and Ackerman's Surgical Pathology.
- ii) Modern Surgical Pathology.

Gulshan Yadav, MD
Consultant Pathologist