

Patient Name	Mrs. VIDHYA	Client Name	Yadav Lab-B	Specimen Received	26/05/19
Age/Sex	60 Years/Female	Client Code	MOLQ1095CM	Specimen Type	Tissue
Patient ID	011905260233	Ref. Doctor	Dr. MANJU YADAV	Collection Date	26/05/19
Specimen ID	MOLQ/B-977/19			Report Date	29/05/19

SURGICAL PATHOLOGY REPORT

Uterus

DIAGNOSIS

Chronic Cervicitis.

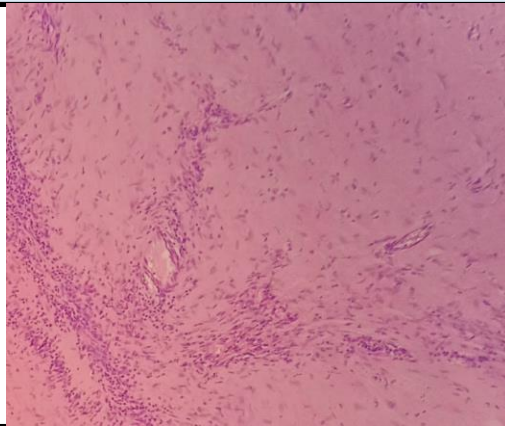

SPECIMEN

Uterus

GROSS

Received 10x4cm uterus with cervix.

Microscopy

Section examined shows

Endometrium with simple hyperplasia without atypia.

Myometrium with muscle bundles.

Cervix with mononuclear inflammatory cells seen.

Note : All biopsy specimen will be stored for 15 (fifteen) days, block and slides for 5 (five) years only from the time of receipt at the laboratory. No request, for any of the above, will be entertained after the due date.

Reference

- i) Rosai and Ackerman's Surgical Pathology.
- ii) Modern Surgical Pathology.


Gulshan Yadav, MD
Consultant Pathologist