

Patient Name	Ms. YASMEENA /BODROO	Client Name	Patients Care Clinical	Specimen Received	25/05/19
Age/Sex	30 Years/Female		Laboratory, Jammu & Kashmir	Specimen Type	Tissue
Patient ID	011905230198	Client Code	MolQ1839P	Collection Date	25/05/19
Specimen ID	MOLQ/B-956/19	Ref. Doctor	SARA DGO	Report Date	29/05/19

SURGICAL PATHOLOGY REPORT

Lipoma

DIAGNOSIS

Lipoma

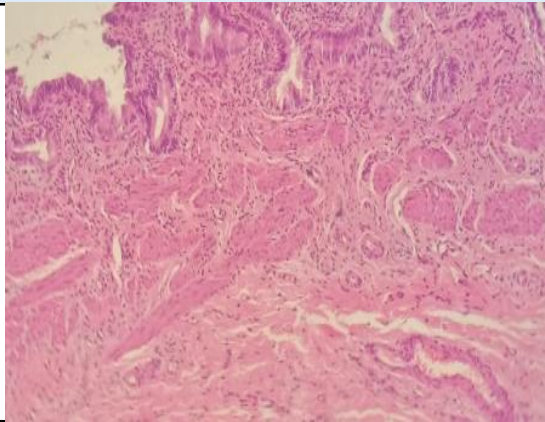

SPECIMEN

Lipoma

GROSS

Received 9x8cm yellowish tissue piece.

Microscopy

Section examined shows mature adipose cells with fibocollagenous tissue and few inflammatory cells. No malignant and no granuloma seen.

Note : All biopsy specimen will be stored for 15 (fifteen)days, block and slides for 5(five) years only from the time of receipt at the laboratory. No request ,for any of the above ,will be entertained after the due date.

Reference

- i) Rosai and Ackerman's Surgical Pathology.
- ii) Modern Surgical Pathology.

Gulshan Yadav, MD
Consultant Pathologist