

CERTIFICATE OF MEDICAL FITNESS

This is to certify that I have conducted the clinical examination

of AMARJEET KAUR on 06th May 2013

After reviewing the medical history and on clinical examination it has been found that he/she is

	Tick
<ul style="list-style-type: none"> • Medically Fit 	<input type="checkbox"/>
<ul style="list-style-type: none"> • Fit with restrictions/recommendations <p>Though following restrictions have been revealed, in my opinion, these are not impediments to the job.</p> <p>1. <u>Dyslipidaemia</u></p> <p>2. <u>PCOS</u></p> <p>3.</p> <p>However the employee should follow the advice/medication that has been communicated to him/her.</p> <p>Review after <u>6 m</u></p>	<input type="checkbox"/>
<ul style="list-style-type: none"> • Currently Unfit. Review after _____ recommended • Unfit 	<input type="checkbox"/>

Dr. [Signature]

Medical Officer
The Apollo Clinic, (Location)
MBBS,
Consulting Physician
Regd. No. 7513 (HMC)

This certificate is not meant for medico-legal purposes

Mrs.Amarjeet Kaur
Female 35Years

HR	: 58	bpm
P	: 114	ms
PR	: 155	ms
QRS	: 79	ms
QT/QTc	: 407/401	ms
P/QRS/T	: 65/62/39	°
RV5/SV1	: 1.113/0.453	mV

Diagnosis Information:

Sinus Bradycardia with Sinus Arrhythmia
Prolonged P-wave
QS Wave in lead V1

Report Confirmed by:

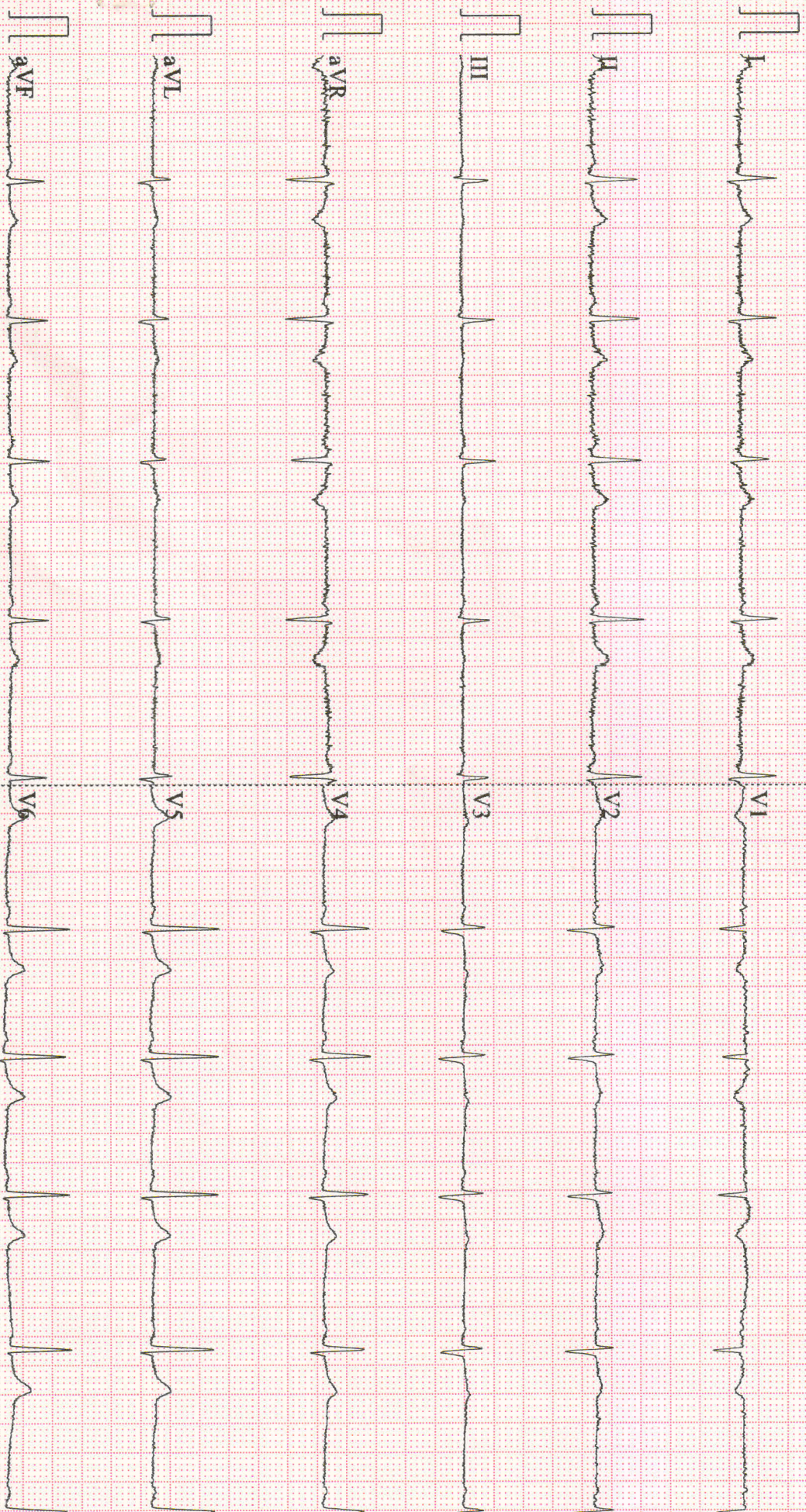

Radiology Report

Name : Mrs. Amarjeet Kaur
Age/Gender : 35 Y/F
Prescribed Doctor : Self

MR No : MR006562
Visit ID : OP013655
Report Date : 08-05-2019 15:48

X-Ray

X-RAY CHEST PA VIEW

Bilateral lung fields appears to be clear. No obvious pulmonary parenchymal lesion is seen.

Trachea is central.

Cardiac configuration appears to be normal with normal cardio-thoracic ratio.

Both costo phrenic angles and domes of diaphragm are normal.

Visualized soft tissue and bony thoracic cage appears to be normal.

PLEASE CORRELATE CLINICALLY.


DR. PAWAN JOON
MD (Radio-diagnosis)

Radiology Report

Name : Mrs. Amarjeet Kaur
Age/Gender : 35 Y/F
Prescribed Doctor : Self

MR No : MR006562
Visit ID : OP013423
Report Date : 06-05-2019 09:41

Ultrasound

USG EXAMINATION : WHOLE ABDOMEN

Liver shows normal shape and size with homogenous echo texture. Intrahepatic biliary radicals are not dilated. No focal lesion is seen. **Portal Vein** shows normal calibre.

Gall bladder shows physiological distension and normal wall thickness. No calculus or mass is seen in the lumen.

CBD is normal in diameter. No calculus is seen

Pancreas is normal in size, shape and echo texture.

Spleen is normal in shape, size and echo texture.

Right kidney show normal shape & size. Cortico-medullary differentiation is maintained. Right kidney show no calculus or hydronephrosis. Right kidney measures 100 x 37mm.

Left kidney show normal shape & size. Cortico-medullary differentiation is maintained. Left kidney show no calculus or hydronephrosis. Left kidney measures 103 x 41mm.

No free fluid is seen in the intra-peritoneal cavity. No evidence of mesenteric lymphadenopathy is seen.

Urinary bladder is normal shape and size with normal wall thickness. No mass or calculus is seen.

Uterus shows normal shape, size and echo texture. No focal lesion is seen. Uterus measures 94 x 50 x 40mm. Endometrial thickness is 6 mm..

Left ovary is bulky & multiple small follicles are seen in both ovaries prominently arranged periphery.

Right ovary measures 28 x 27 x 22mm (Vol-9.1cc).

Left ovary measures 40 x 26 x 20mm (Vol-11.3cc).

Cul-de-sac is clear.

Imp:- Polycystic ovaries.

Adv:- Clinical-hormonal profile correlation.



Dr. PAWAN JOON
MD (Radio Diagnosis)
Vivekanand Arogya Kendra
Regn. No. NMC-13523

उपलब्ध ओ.पी.डी. सुविधाएँ

- हृदय रोग चिकित्सा
(Cardiology)
- बाल एवं भ्रूण रोग चिकित्सा
(Paediatrics & Fetal Medicine)
- बाल रोग चिकित्सा
(Paediatrics)
- स्त्री रोग चिकित्सा
(Gynaecology)
- हड्डी रोग चिकित्सा
(Orthopaedics)
- दन्त चिकित्सा
(Dental Care)
- सामान्य चिकित्सा
(General Physician)
- फिजियोथैरेपी
(Physiotherapy)
- चर्म रोग चिकित्सा
(Dermatology)
- मूत्र रोग चिकित्सा
(Urology)
- गुर्दा रोग चिकित्सा
(Nephrology)

उपलब्ध जाँच

- डायलिसिस (Dialysis)
- अल्ट्रासाउण्ड (Ultrasound)
- ईको (Echo)
- स्ट्रेस ईको (Stress Echo)
- टी.एम.टी. (T.M.T.)
- पी.एफ.टी. (Lung Function Test)
- ई.सी.जी. (E.C.G.)
- ई.ई.जी. (E.E.G.)
- एक्स-रे (X-Ray)
- मैमोग्राफी (Mammography)
- ओ.पी.जी. (Dental X-Ray)
- हॉल्टर टेस्ट (Holter Test)

Ref. No.:.....

Date:.....

Name of patient: Mrs. Amarjeet Kaur	Age: 35	M/F: F
Consultant:	Speciality: Package	
MR No : MR006562	Visit No: OP013423	Date: 06-05-2019

*gumai. consultation is
fine. she don't
have any medical
issue.*

Sub

Not for Medico Legal Purpose

खून एवं मल-मूत्र की जाँच NABL द्वारा मान्यता प्राप्त MoIQ लैब द्वारा की जाती है।

सम्पर्क सूत्र: 0124-2224102 / 103 / 104 | Mob.: 8683061905, 8683061906

ओ.पी.डी. पर्ची का शुल्क केवल तीन दिन के लिए मान्य रहेगा।

उपलब्ध ओ.पी.डी. सुविधाएँ

- हृदय रोग चिकित्सा
(Cardiology)
- बाल एवं भ्रूण रोग चिकित्सा
(Paediatrics & Fetal Medicine)
- बाल रोग चिकित्सा
(Paediatrics)
- स्त्री रोग चिकित्सा
(Gynaecology)
- हड्डी रोग चिकित्सा
(Orthopaedics)
- दन्त चिकित्सा
(Dental Care)
- सामान्य चिकित्सा
(General Physician)
- फिजियोथैरेपी
(Physiotherapy)
- चर्म रोग चिकित्सा
(Dermatology)
- मूत्र रोग चिकित्सा
(Urology)
- गुर्दा रोग चिकित्सा
(Nephrology)

उपलब्ध जाँच

- डायलिसिस (Dialysis)
- अल्ट्रासाउण्ड (Ultrasound)
- ईको (Echo)
- स्ट्रेस ईको (Stress Echo)
- टी.एम.टी. (T.M.T.)
- पी.एफ.टी. (Lung Function Test)
- ई.सी.जी. (E.C.G.)
- ई.ई.जी. (E.E.G.)
- एक्स-रे (X-Ray)
- मैमोग्राफी (Mammography)
- ओ.पी.जी. (Dental X-Ray)
- हॉल्टर टेस्ट (Holter Test)

Ref. No.:.....

Date:.....

Name of patient: Mrs. Amarjeet Kaur	Age: 35	M/F: F
Consultant:	Speciality: Package	
MR No : MR006562	Visit No: OP013423	Date: 06-05-2019

Height - 162.5 cm

Weight - 68 kg

BMI - 25.75

B.P. - 108/70 mmHg.

Pulse - 70/min regular

ENT. - (5) TM, normal
NO perforation
NO NOE.

Not for Medico Legal Purpose

रून एवं मल-मूत्र की जाँच NABL द्वारा मान्यता प्राप्त MoIQ लैब द्वारा की जाती है।

सम्पर्क सूत्र: 0124-2224102 / 103 / 104 | Mob.: 8683061905, 8683061906

ओ.पी.डी. पर्ची का शुल्क केवल तीन दिन के लिए मान्य रहेगा।

Date : 3rd May, 2019

Name : Amarjeet Kaur

This has reference to the discussions you had with us. We are pleased to engage you as Cabin Crew Incharge in TATA SIA Airlines Limited, on a fixed term contract for a period of 5 (five) years.

Your initial place of work will be at National Capital Region and you will be expected to attend the office during the working hours as decided by the Company.

The Engagement will automatically come to an end on the expiry of the aforesaid period without any further action between us and no notice pay or compensation of whatever nature shall be payable to you in this connection. Since your Engagement is for a specified period, you will neither have any right or a lien on the work profile and the assignments held by you. Also, you will not claim regular employment in the Company.

The company however, may at its discretion renew the terms and conditions of engagement at the expiry of the term.

Your joining is subject to the following conditions:

1. Submission of Valid Passport Copy & all documents as per the list before your DOJ.
2. On receipt of satisfactory Employment References, Background Verification and Medical fitness.

A detailed agreement letter will be issued to you as you join the company. Please also initiate separation formalities with your present employer based on this letter.

Please note: The appointment letter will be shared with you after completion of the medicals and background check.

In case you are an outstation candidate company will provide you the guest house facility for 14 days starting from your date of joining and travel ticket (Only Vistara Destinations).

We look forward to a long and mutually beneficial association.

Yours sincerely,
For TATA SIA AIRLINES LIMITED


Deepa Chadha
Sr. VP – Human Resources & Corporate Affairs

TATA SIA Airlines Limited



भारत सरकार



आधार

भारतीय विशिष्ट पहचान प्राधिकरण

भारत सरकार

Unique Identification Authority of India

Government of India

नामांकन क्रम / Enrollment No.: 2077/78003/30290

To

अमरजीत कौर

Amarjeet Kaur

D/O: Swaran Singh

PLOT NO-13 B, FLAT NO-64, THE PALMS

Dwarka Sec-6

Dwarka Sec-6

Delhi Cantonment South West Delhi

Delhi 110075

9999097272

11143926



MD111439263FH



आपका आधार क्रमांक / Your Aadhaar No. :

8748 5757 9012

मेरा आधार, मेरी पहचान



भारत सरकार

Government of India



अमरजीत कौर

Amarjeet Kaur

जन्म तिथि / DOB : 24/05/1983

महिला / Female



8748 5757 9012

मेरा आधार, मेरी पहचान