

Patient Name	Ms. ANAMIKA	Client Name	Kriti Healthcare	Specimen Received	18/05/19
Age/Sex	13 YRS/F	Client Code		Specimen Type	Tissue
Patient ID	011905180167	Ref. Doctor		Collection Date	18/05/19
Specimen ID	MOLQ/B-899/19			Report Date	27/05/19

SURGICAL PATHOLOGY REPORT

Parasitic cyst

DIAGNOSIS

Parasitic infestation with inflammation.

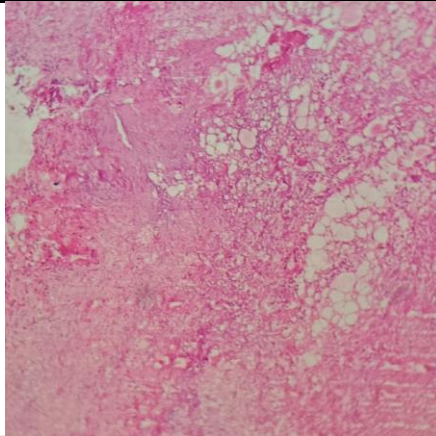

SPECIMEN

Parasitic cyst

GROSS

Received two 1x1cm greyish white tissue piece.

Microscopy

Section examined shows fibro collagenous tissue, inflammatory cells (lymphocyte, macrophages, polymorphs).

No granuloma and no malignant cells seen.

Note : All biopsy specimen will be stored for 15 (fifteen)days, block and slides for 5(five) years only from the time of receipt at the laboratory. No request ,for any of the above ,will be entertained after the due date.

Reference

- i) Rosai and Ackerman's Surgical Pathology.
- ii) Modern Surgical Pathology.

A handwritten signature in black ink, appearing to read 'Gulshan', written over a light blue rectangular background.

Gulshan Yadav, MD
Consultant Pathologist