

**Patient Name** RANBIR SINGH 30879  
**Age/Sex** 36 YRS/M  
**Patient ID** 011905170311  
**Specimen ID** MOLQ/B-896/19

**Client Name** Pushpanjali Hospital  
(Rewari)  
**ReferBy** DR.S P YADAV

**Specimen Received** 17/05/19  
**Specimen Type** Tissue  
**Collection Date** 17/05/19  
**Report Date** 27/05/19

## SURGICAL PATHOLOGY REPORT

### Testis

#### Benign testicular adnexal tumor.

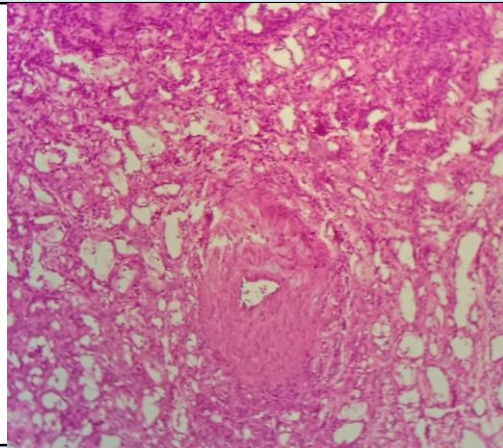

#### **SPECIMEN**

Testis

#### **GROSS**

Received 2.5x2.3cm greyish white tissue piece.

#### **Microscopy**

Section examined shows large number of glands formation with cuboidal epithelium lining small round nucleus surrounding by fibro collagenous tissue and blood vessels with inflammatory cells.

**Note :** All biopsy specimen will be stored for 15 (fifteen) days, block and slides for 5 (five) years only from the time of receipt at the laboratory. No request for any of the above, will be entertained after the due date.

#### **Reference**

- i) Rosai and Ackerman's Surgical Pathology.
- ii) Modern Surgical Pathology.



**Gulshan Yadav, MD**  
Consultant Pathologist