

Patient Name	PRIYANKA W/O PARMOD	Client Name	Dr. Sharma Diagnostics	Specimen Received	23/05/2019
Age/Sex	29 YRS/F	(Palwal)		Specimen Type	Tissue
Patient ID	011905230256	Client Code		Collection	23/05/2019
Specimen ID	MOLQ/B-940/19	Ref. Doctor	C/O VARDHAN NURSING	Report Date	25/05/2019

HOME PALWAL

SURGICAL PATHOLOGY REPORT

Bartholin cyst

DIAGNOSIS

Bartholin cyst

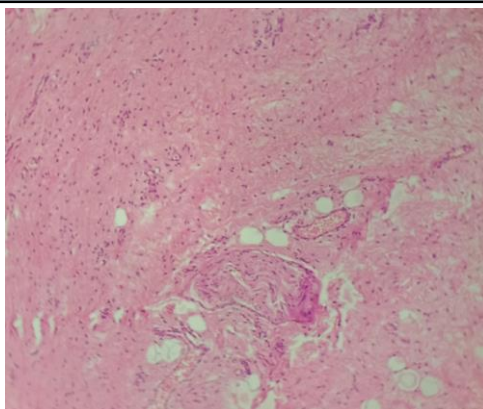

SPECIMEN

Bartholin cyst

GROSS

Received 3x3.1cm cystic tissue piece cut section shows mucoid material.

Microscopy

Section examined shows epithelium lining with multilayring with small round nucleus and stroma cells, blood vessels. No granuloma and no malignant cells seen

Note : All biopsy specimen will be stored for 15 (fifteen)days, block and slides for 5(five) years only from the time of receipt at the laboratory. No request ,for any of the above ,will be entertained after the due date.

Reference

- i) Rosai and Ackerman's Surgical Pathology.
- ii) Modern Surgical Pathology.

Gulshan Yadav, MD
Consultant Pathologist